## **UC Irvine** UC Irvine Previously Published Works

## Title

Primary spinal infections in patients with solid organ transplant: a systematic literature review and illustrative case

**Permalink** https://escholarship.org/uc/item/6pv013g8

**Journal** Journal of Neurosurgery Case Lessons, 3(26)

**ISSN** 2694-1902

## **Authors**

Hatter, Matthew J Beyer, Ryan S Camino-Willhuber, Gaston <u>et al.</u>

**Publication Date** 

2022-06-01

### DOI

10.3171/case22157

Peer reviewed

J Neurosurg Case Lessons 3(26): CASE22157, 2022 DOI: 10.3171/CASE22157

# Primary spinal infections in patients with solid organ transplant: a systematic literature review and illustrative case

Matthew J. Hatter, BA,<sup>1</sup> Ryan S. Beyer, BS,<sup>1</sup> Gaston Camino-Willhuber, MD,<sup>2</sup> Austin Franklin, BA,<sup>1</sup> Nolan J. Brown, BS,<sup>1</sup> Sohaib Hashmi, MD,<sup>2</sup> Michael Oh, MD,<sup>3</sup> Nitin Bhatia, MD,<sup>2</sup> and Yu-Po Lee, MD<sup>2</sup>

<sup>1</sup>School of Medicine, and Departments of <sup>2</sup>Orthopaedics and <sup>3</sup>Neurosurgery, University of California, Irvine, Irvine, California

**BACKGROUND** Primary spinal infections (PSIs) are a group of uncommon but serious infectious diseases considered more prevalent and aggressive among patients with chronic immunocompromised states. Association of PSI and solid organ transplant has not been systematically analyzed. The authors performed a systematic review analyzing clinical presentation and mortality of patients with PSI in the setting of solid organ transplant.

**OBSERVATIONS** PSIs in patients with immunosuppressive therapy, such as those with solid organ transplant, may behave differently in terms of epidemiology, clinical presentation, and outcomes compared with nonimmunosuppressed patients. Overall PSI in solid organ transplant patients is associated with a high rate of neurological compromise, postoperative complications, and mortality.

**LESSONS** Accurate diagnosis and appropriate treatment of PSI require a multidisciplinary effort. Localized pain is the most frequently reported symptom associated with PSI. As opposed to PSI in patients without transplant, inflammatory and infectious markers such as white blood cells and C-reactive protein are often not elevated. Furthermore, the causative microorganism profile varies significantly when compared to pyogenic spinal infection in patients without transplant. *Aspergillus* species was responsible for spondylodiscitis in transplant patients in more than 50% of cases, and the incidence of *Aspergillus* infection is projected to rise in the coming years.

https://thejns.org/doi/abs/10.3171/CASE22157

KEYWORDS spondylodiscitis; solid organ transplant; vertebral osteomyelitis; complications

The number of patients who received solid organ transplant during 2021 was higher than in any prior year on record.<sup>1</sup> Improvements in surgical technique and immunosuppressive regimens have led to increased success rates and greater life expectancy for solid organ transplant recipients. In an attempt to prevent transplant rejection, solid organ transplant recipients frequently receive intense immunosuppression. Typical immuno-suppressive regimens following organ transplant include glucocorticoids, antimetabolites such as azathioprine and mycophenolate mofetil, calcineurin inhibitors, and monoclonal antibodies.<sup>2–5</sup> Regimens consisting of one or any combination of these drugs lead to a decrease in both the humoral and cellular immune responses. This global immunosuppression, paired with the at-risk characteristics of patients receiving solid organ transplantation, leads to an increased susceptibility to spinal infection.

Primary spinal infection (PSI), a term that encompasses a range of clinical conditions including spondylitis, discitis, spondylodiscitis, vertebral osteomyelitis, spinal epidural abscess, and paravertebral abscess, is a group of infections of the intervertebral disc, the bordering vertebra, or the epidural space. In the general population, PSI is a relatively uncommon orthopedic problem reported to range from 1:100,000 to 1:250,000 per year.<sup>6</sup> However, PSI has been shown to be a major cause of morbidity and mortality in individuals with comorbidities, leading to altered immune status such as pharmacological immunosuppression following solid organ transplant.<sup>6,7</sup> The incidence of PSI appears to be on the rise. The observation is likely secondary to the increasing prevalence of immunocompromised persons, increasing numbers of invasive spinal procedures, intravenous drug abuse, increasing life expectancy for patients with chronic debilitating diseases, emergence of drug-resistant microorganisms, and development of complex comorbidities. Higher diagnostic awareness and yield have likely played an important role in the increased incidence of PSI.<sup>8,9</sup>

SUBMITTED March 30, 2022. ACCEPTED April 22, 2022.

ABBREVIATIONS CRP = C-reactive protein; IFI = invasive fungal infection; PSI = primary spinal infection; WBC = white blood cell. INCLUDE WHEN CITING Published June 27, 2022; DOI: 10.3171/CASE22157.

<sup>© 2022</sup> The authors, CC BY-NC-ND 4.0 (http://creativecommons.org/licenses/by-nc-nd/4.0/).

The accurate diagnosis and appropriate treatment of PSI requires a multidisciplinary effort consisting of laboratory studies, imaging, and nonoperative and operative approaches. Because of the inconsistency in presenting signs of PSI, clinician attentiveness with sensible use of diagnostic tests and radiographic studies provides the most generative means of diagnosing a spinal infection.<sup>10</sup> It is important to note that PSI has historically been diagnosed late in the disease course as a result of its association with nonspecific symptoms such as generalized back pain. This clinical characteristic enables infectious spread, with neurological complications and even death.<sup>11</sup> The previous point is particularly true in chronically immunocompromised patients having received solid organ transplant. With regards to the association between solid organ transplant and PSI, invasive fungal infections (IFIs) are aggressive and associated with high mortality rates.<sup>12,13</sup> Candida and Aspergillus account for most IFIs status after solid organ transplant. In the last decade, epidemiological data have shown a reduction in infections with Candida as the causative organism but a rise in infectious sequelae attributable to Aspergillus.<sup>14</sup> Overall, Candida and Aspergillus account for more than 80% of IFIs in solid organ transplantation.12 The type of solid organ transplant is also implicated in the likelihood of mycosis: among all types of transplant recipients, small bowel is most susceptible to IFIs, with an incidence of 40%-59%, of which 90% are attributable to Candida. This is followed by lung and heart/lung transplantation, with an IFI incidence of 10%-44%, of which Candida accounts for 43%-72% and Aspergillus accounts for 25%-50%. Liver and heart transplantation are also susceptible to IFI, with incidence rates of 4%-42% and 3%-21%, respectively, with causative microorganisms of 35%-91% Candida and 70%-90% Aspergillus, respectively.<sup>14</sup> Our review found 62.5% of PSIs (n = 25) to be attributable to fungal infections, with 52.5% (n = 21) due to Aspergillus species.

To our knowledge, no comprehensive systematic review concerning the overall incidence, characteristics, prognosis, and estimated mortality in patients with spinal infection secondary to solid organ transplant has been performed. Therefore, the objective of this study is to analyze, through a systematic literature review, the baseline characteristics, clinical presentation, and mortality of patients with spinal infection in the setting of solid organ transplant.

#### **Illustrative Case**

A 68-year-old man with a medical history of liver transplant performed 3 years earlier because of systemic amyloidosis diagnosed 12 years earlier presented for low back pain of 35 days' duration. The patient was on a two-postliver-transplant immunosuppressant medication regimen that included cyclosporin and azathioprine. He did not report any apparent trauma or event that incited his low back pain. The patient rated his pain as 8 on a scale of 10 and denied fever, leg pain, or weakness. Imaging studies showed T12-L1 disc unit erosion (Figs. 1 and 2) resembling spondylodiscitis. Blood cultures were negative, and white blood cell (WBC) count was 12,100 mm<sup>3</sup> with C-reactive protein (CRP) of 89 mg/dL at the time of admission. Because of intense low back pain indicative of possible spondylodiscitis, broad-spectrum antibiotics were started, and surgery was indicated. The patient received T11-L2 posterior instrumented fusion plus interbody irrigation and debridement (Fig. 3). Operative duration was 220 minutes, and estimated blood loss was 240 mL. Immediate postoperative follow-up showed back pain improvement. Cultures grew Aspergillus fumigatus species, and antibiotics were switched to cover this fungus. However, on postoperative day 7, the patient developed fever and disorientation. His WBC was 14,000 and CRP was 55 mg/dL. The patient's condition deteriorated rapidly as he developed hypotension, and septic shock was diagnosed. Ultimately, the patient died because of septic shock.

## Discussion

#### Observations

PSIs in patients with immunosuppressive therapy, such as those with solid organ transplant, may behave differently in terms of

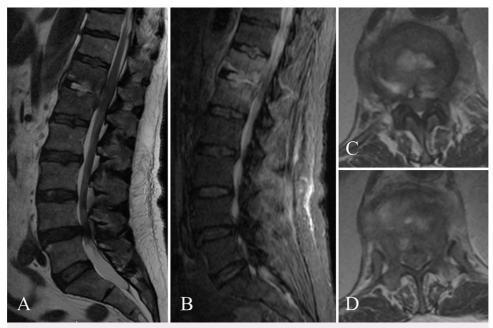

FIG. 1. Sagittal (A and B) and axial (C and D) magnetic resonance images showing T12–L1 compromise with slight spinal canal involvement.

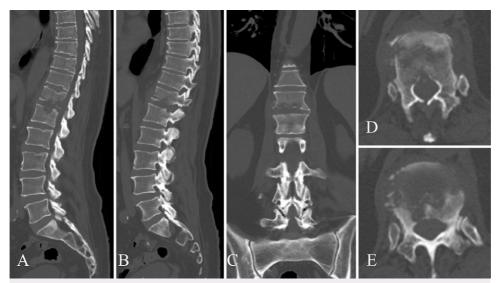

FIG. 2. Sagittal (A and B), coronal (C), and axial (D and E) computed tomography scans showing osseous involvement and bony erosion.

epidemiology, clinical presentation, and outcomes compared with nonimmunosuppressed patients. A systematic literature search was performed in PubMed, Web of Science, and Google Scholar in November 2021 to identify studies reporting the outcome of pyogenic spinal infection in patients with solid organ transplant. The search strategy for PubMed, Web of Science, and Google Scholar is displayed in Appendix A. We performed the literature search with records filtered from January 2000 to November 2021. Records identified through the searches were added to a database, and duplicates were removed. Titles and abstracts from PubMed were screened by one reviewer (G.C.W.), from Web of Science by one reviewer (R.B.), and from Google Scholar by one reviewer (M.H.). The articles were limited to human studies published in English. Editorials, reviews, and letters to the editor were excluded. This systematic review was reported in accordance with the Preferred

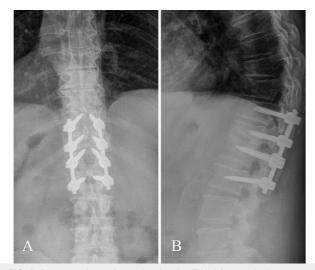

FIG. 3. Postoperative radiographs showing T11–L2 posterior instrumentation and debridement.

Reporting Items for Systematic Reviews and Meta-Analyses (PRISMA)<sup>15</sup> (Fig. 4). Upon careful review, 13 articles published between 2010 and 2018 met the studies inclusion/exclusion criteria,<sup>16-28</sup> including 2 case series, 10 case reports, and 1 case-control study (Table 1). These studies featured a total of 67 patients, of whom 40 met inclusion criteria (mean age, 47 years; range, 17 to 80 years; 67.8% males). Lumbar infection was the most common presentation (72.5%), with *Aspergillus fumigatus* (37.5%) as the main causative microorganism. Neurological compromise was present in 22.5% of patients. Surgical intervention occurred in 50% of patients (n = 20), and the average antibiotic duration was 20.75 days (n = 21). Post-operative complication rate was 33.33% (n = 6), with a 30- and 90-day mortality rate of 33.3%.

Regarding clinical presentation, localized pain was the most frequent symptom (observed in 90%); interestingly, fever was present in only 30% of patients, and neurological compromise was found in 22%. Surprisingly, WBC and CRP levels were elevated in a low percentage of patients (12% and 22%, respectively), and similar findings were observed for fever, present in only 30% of patients. Those findings are opposite to observations in large series in patients without transplant. In 207 patients, Pola et al.<sup>29</sup> observed the presence of fever in 64.3%, with CRP level elevated in 92.5% of patients and WBC count elevated in 35.8% of patients.

It is worth mentioning that 17% of patients had multifocal infections at the time of diagnosis. Henkelmann et al.,<sup>30</sup> in a retrospective series of 69 patients, found a prevalence of multifocal spondylodiscitis of 13%. Similar prevalence was observed by Stangenberg in 211 patients.<sup>31</sup> Pola et al.<sup>29</sup> found that 53 patients had multifocal involvement (26%). Of note, the prevalence of comorbidities in this study was almost 70%. Moreover, 23% of patients had postsurgical infection.

It is known that some factors increase the risk for spondylodiscitis, such as diabetes or renal insufficiency.<sup>32</sup> However, no direct relationship between multifocal involvement and severity has been found in the literature.<sup>27</sup> Additionally, in a systematic review of 212 patients, Madhavan et al.<sup>33</sup> only found 0.9% of multifocal

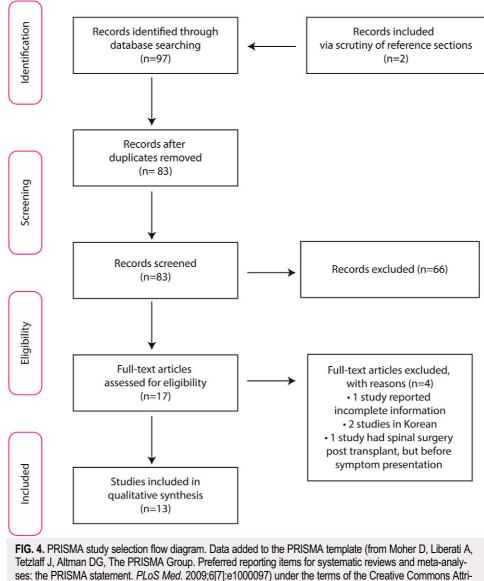

bution License.

compromise while mortality was 24%. The highest prevalence of multifocal involvement was reported in a systematic review of 112 patients with vertebral aspergillosis, with the authors reporting a prevalence of 32%.<sup>34</sup> Considering that the most frequent causative microorganism in our study was *Aspergillus*, that could explain the relatively higher prevalence of multifocal involvement.

#### Limitations

Our study has some limitations. First, all data are provided by case series and case reports; therefore, the quality of this study relies on the quality of the included articles. However, considering the relatively rare occurrence of this condition, it is the best and most recent evidence related to spondylodiscitis in solid organ transplant patients. Of the 40 patients who were included in this systematic review, only 7 patients died. However, time of death was only reported for 3 of these 7 patients, thus potentially changing our measurements of 30-day, 1-year, and 2-year mortality due to the smaller denominator. Because spondylodiscitis and solid organ transplant are both expected to increase over the next few years, this association should be considered, emphasizing the need for early detection and proper treatment.

#### Lessons

It is important to mention that the causative microorganism profile varies significantly when compared to pyogenic spinal infection in general. Based on large case series, it is known that main microorganisms involved in spondylodiscitis are *Mycobacterium tuberculosis* and *Staphylococcus* species.<sup>35,36</sup> Interestingly, in our study, *Aspergillus* was the most common agent (52%) followed by *Staphylococcus* species. Vertebral aspergillosis is a relatively rare and often misdiagnosed entity that usually requires long-term antibiotic treatment and surgical treatment. In the previously mentioned

	Study	No. of	Ag	Type of Solid Organ		Level of	Main	Neurological		Time Btwn	Antimicrobial	
Authors & Year Belvisi et al	Design CR	- Pts	Sex 61, F	Transplant Liver	Pathology L4–5	Manifestation Lumbar (1)	Microorganism Streptococcus	Deficit 1	8 ₹	Sxs & Op 7 davs*	Tx Duration 6 wks	Last FU 1 mo
2013 <sup>16</sup>					spondylodiscitis		pneumoniae (1)		- 1			
Buzelé et al., 2015 <sup>17</sup>	1:3 case- control	თ	Mean, 52.7; range, 28–61	Liver (9)	Vertebral osteomyelitis (9), epidural abscess (5)	Thoracic (3), lumbar (4), multifocal (2)	Staphylococcus aureus (2), Escherichia coli (1), Aspergillus fumigatus (2), Mycobacterium tuberculosis (1), no growth (2)	ო	~	5 wks (range, 1–9 wks)*	Median, 12 wks; range, 6-88 wks	Median, 48 wks; range, 7–150 wks
Ersoy et al., 2011 <sup>18</sup>	CR	-	46, M	Kidney	T8-9 & L2-3 spondylodiscitis	Thoracic (1), lumbar (1), multifocal (1)	A. fumigatus (1)	NA	-	82 days	6 mos	18 mos
Falakassa et al., 2014 <sup>19</sup>	S	Q	Mean, 63; range, 51–80; 4M, 2F	Kidney (2), liver (2), combined liver/kidney (2)	Spondylodiscitis (6), epidural abscess (1)	Thoracic (2), lumbar (4)	S. aureus (1), E. coli (2), Streptococcus gallolyticus (1), Staphylococcus epidermidis (1), Enterococcus faecalis (1)	~	4	Я	7 wks (2), NR (4)	Mean, 20 mos
Freiberg et al., 2019 <sup>20</sup>	S	~	49, M	kidney	L2–5 & S1–2 epidural abscesses	Lumbosacral (1), multifocal (1)	Nocardia cyriacigeorgica (1)	NA	NA	2 wks*	12 mos	12 mos
Li et al., 2010 <sup>21</sup>	CS	15	Mean, 43.2; range, 18–59; 12M, 3F	Liver (3), kidney (4), heart (7), SPK (1)	Spondylodiscitis (15)	Cervical (1), thoracic (4), lumbar (13), multifocal (3)	A. fumigatus (11), Aspergillus flavus (2), Aspergillus (2)	ო	თ	NR	N	N
Li et al., 2012 <sup>22</sup>	SR	-	44, M	Liver	L4–5, L5–S1 spondylodiscitis	Lumbar (1)	A. flavus (1)	ΝA	-	4 mos	20 wks	20 wks
Luijk et al., 2011 <sup>23</sup>	CR	-	17, F	Lung	L2–3 spondylodiscitis	Lumbar (1)	Scedosporium apiospermum (1)	NA	NA	2 mos*	3.5 yrs	6 yrs
Navanukroh et al., 2014 <sup>24</sup>	CR	~	42, F	Kidney	S1 osteomyelitis, epidural abscess L4–S1	Lumbar (1)	Cunninghamella bertholletiae (1)	-	<del></del>	12 days	3 mos	3 mos
Tv et al., 2015 <sup>25</sup>	SS	-	34, M	Kidney	Thoracic spondvlodiscitis	Thoracic (1)	A. fumigatus (1)	AN	~	2 mos	16 days	16 days

» CONTINUED FROM PAGE 5	PAGE 5											
TABLE 1. Summary of studies included	ary of stu	dies inclu	uded									
Study Authors & Year Design	Study Design	No. of Pts	Study No. of Age (yrs), Design Pts Sex	Type of Solid Organ Transplant	Pathology	Level of Manifestation	Main Microorganism	Neurological Deficit (	ð	Time Btwn Sxs & Op	surological Time Btwn Antimicrobial Deficit Op Sxs & Op Tx Duration Last FU	Last FU
Silva et al., 2015 <sup>26</sup>	СR	-	71, F	Heart	T6 vertebral osteomyelitis	Thoracic (1)	Mycobacterium abscessus (1)	NA	MA	NA 2 mos*	3 mos	11 mos
Thomson et al., 2015 <sup>27</sup>	К	-	19, F	Lung	T12-L3 spondylodiscitis	Thoracic (1), lumbar (1), multifocal (1)	S. apiospermum (1)	NA	-	5 yrs	9.5 mos	3.5 mos
Zhu et al., 2011 <sup>28</sup>	К	-	46, M	Liver	L1–5 spondylodiscitis	Lumbar (1)	A. flavus (1)	NA	-	66 days	15 mos	27 mos
CR = case report; CS = case series; FL * Time between symptoms and diagnosis.	SS = case	series; FU diagnosis.	= follow-up; NI	R = not reported;	CR = case report; CS = case series; FU = follow-up; NR = not reported; Pts = patients; Sxs = symptoms; Tx = treatment. * Time between symptoms and diagnosis.	= symptoms; Tx = ti	reatment.					

review of patients with vertebral aspergillosis, organ transplant was the most common risk factor, observed in 15 patients (13.5%), followed by acute myeloid leukemia and previous tuberculosis. Those findings support the fact that Aspergillus vertebral infection is higher in patients with organ transplant.<sup>35</sup> This important association should be emphasized because of the increased number of immunocompromised patients during the last decades.37,38 Moreover, considering that Aspergillus is the most common infection in solid organ transplant recipients.<sup>39-41</sup> it is important to highlight that any new back pain should raise suspicion of vertebral infection in this population. Our review vielded a relatively higher rate of postoperative complications in the 18 patients who received surgical intervention (33.6%; n = 6) and a mortality rate of 17.5% (n = 7). IFIs are particularly challenging to diagnose because of a lack of reliable diagnostic measures.42-45 In the context of most PSIs in this review being caused by fungal infections (62.5%; n = 25), this highlights the aggressive nature of IFIs and the importance of early identification and treatment interventions status after solid organ transplantation.

Spondylodiscitis in solid organ transplant patients was found to be caused by *Aspergillus* species in more than 50% of cases and is associated with higher rate of multifocal compromise and higher mortality when compared to nontransplant recipients. This association should be considered because both spondylodiscitis and solid organ transplantation are expected to increase over the next few years. This finding is in alignment with current trends in the literature regarding the increased prevalence of *Aspergillus* species IFIs. Specifically, while the prevalence of IFIs status after solid organ transplant has decreased over the past decade as a whole, largely because of improvements in transplant surgical methods, infections related to *Aspergillus* species specifically have been on the rise.<sup>14</sup>

#### References

- United Network of Organ Sharing. Scientific registry. Accessed March 4, 2022. https://www.unos.org.
- Vacca A, Felli MP, Farina AR, et al. Glucocorticoid receptor-mediated suppression of the interleukin 2 gene expression through impairment of the cooperativity between nuclear factor of activated T cells and AP-1 enhancer elements. J Exp Med. 1992;175(3):637–646.
- Germani G, Pleguezuelo M, Villamil F, et al. Azathioprine in liver transplantation: a reevaluation of its use and a comparison with mycophenolate mofetil. *Am J Transplant.* 2009;9(8):1725–1731.
- Starzl TE, Klintmalm GBG, Porter KA, Iwatsuki S, Schröter GPJ. Liver transplantation with use of cyclosporin A and prednisone. N Engl J Med. 1981;305(5):266–269.
- Watson C, Friend P, Jamieson N, et al. Sirolimus: a potent new immunosuppressant for liver transplantation. *Transplantation*. 1999; 67(4):505–509.
- Duarte RM, Vaccaro AR. Spinal infection: state of the art and management algorithm. *Eur Spine J.* 2013;22(12):2787–2799.
- Cervan AM, Colmenero JDD, Del Arco A, Villanueva F, Guerado E. Spondylodiscitis in patients under haemodyalisis. *Int Orthop.* 2012;36(2):421–426.
- Kehrer M, Pedersen C, Jensen TG, Lassen AT. Increasing incidence of pyogenic spondylodiscitis: a 14-year population-based study. J Infect. 2014;68(4):313–320.
- Fantoni M, Trecarichi EM, Rossi B, et al. Epidemiological and clinical features of pyogenic spondylodiscitis. *Eur Rev Med Pharmacol Sci.* 2012;16(suppl 2):2–7.
- Colmenero JD, Jiménez-Mejías ME, Sánchez-Lora FJ, et al. Pyogenic, tuberculous, and brucellar vertebral osteomyelitis: a descriptive and comparative study of 219 cases. *Ann Rheum Dis.* 1997;56(12):709–715.

- Kapeller P, Fazekas F, Krametter D, et al. Pyogenic infectious spondylitis: clinical, laboratory and MRI features. *Eur Neurol.* 1997;38(2): 94–98.
- 12. Singh N. Fungal infections in the recipients of solid organ transplantation. *Infect Dis Clin North Am.* 2003;17(1):113–134.
- 13. Marik PE. Fungal infections in solid organ transplantation. *Expert Opin Pharmacother*. 2006;7(3):297–305.
- Gabardi S, Kubiak DW, Chandraker AK, Tullius SG. Invasive fungal infections and antifungal therapies in solid organ transplant recipients. *Transpl Int.* 2007;20(12):993–1015.
- PRISMA. Preferred Reporting Items for Systematic Reviews and Meta-analysis. Accessed January 16, 2021. http://prisma-statement. org/.
- Belvisi V, Del Borgo C, Morelli F, et al. Late onset invasive pneumococcal disease in a liver transplanted patient: beyond the Austrian syndrome. *Transpl Infect Dis.* 2013;15(3):E111–E114.
- Buzelé R, Zarrouk V, Francoz C, Durand F, Fantin B. Characteristics of vertebral osteomyelitis after liver transplantation. *Clin Microbiol Infect.* 2015;21(6):573–577.
- Ersoy A, Dizdar OS, Koc AO, Akalin H, Ener B. Aspergillus fumigatus spondylodiskitis in renal transplant patient: voriconazole experience. *Exp Clin Transplant*. 2011;9(4):265–269.
- Falakassa J, Hirsch BP, Norton RP, Mendez-Zfass M, Eismont FJ. Case reviews of infections of the spine in patients with a history of solid organ transplantation. *Spine (Phila Pa 1976)*. 2014;39(19): E1154–E1158.
- Freiberg JA, Saharia KK, Morales MK. An unusual case of *Nocardia cyriacigeorgica* presenting with spinal abscesses in a renal transplant recipient and a review of the literature. *Transpl Infect Dis.* 2019;21(1):e13025.
- Li XF, Liu ZD, Xia Q, Dai LY. Aspergillus spondylodiscitis in solid organ transplant recipients. *Transplant Proc.* 2010;42(10):4513–4517.
- Li XF, Liu ZD, Xia Q, Dai LY, Zhong GB, Chen B. Primary Aspergillus spondylodiscitis in a liver transplant recipient. *Chin Med J (Engl)*. 2012;125(15):2772–2774.
- Luijk B, Ekkelenkamp MB, De Jong PA, et al. Effective prolonged therapy with voriconazole in a lung transplant recipient with spondylodiscitis induced by *Scedosporium apiospermum*. *Case Rep Infect Dis.* 2011;2011:460313.
- Navanukroh O, Jitmuang A, Chayakulkeeree M, Ngamskulrungroj P. Disseminated *Cunninghamella bertholletiae* infection with spinal epidural abscess in a kidney transplant patient: case report and literature review. *Transpl Infect Dis.* 2014;16(4):658–665.
- 25. Tv R, Raghvendra R, Amit G, Daksh G. Aspergillus fumigatus spondylodiscitis with bilateral psoas abscess in a renal transplant patient with pulmonary tuberculosis: a rare case report. Int J Med (Dubai). 2015;3(2):51–52.
- Silva JT, López-Medrano F, Fernández-Ruiz M, et al. Mycobacterium abscessus pulmonary infection complicated with vertebral osteomyelitis in a heart transplant recipient: case report and literature review. Transpl Infect Dis. 2015;17(3):418–423.
- Thomson S, Alibhai K, Winkelaar G, et al. Case report of vertebral osteomyelitis and mycotic abdominal aortic aneurysm caused by *Scedosporium apiospermum* in a lung transplant patient with cystic fibrosis. *Transplant Proc.* 2015;47(1):204–209.
- Zhu LP, Chen XS, Wu JQ, Yang FF, Weng XH. Aspergillus vertebral osteomyelitis and ureteral obstruction after liver transplantation. *Transpl Infect Dis.* 2011;13(2):192–199.
- Pola E, Taccari F, Autore G, et al. Multidisciplinary management of pyogenic spondylodiscitis: epidemiological and clinical features, prognostic factors and long-term outcomes in 207 patients. *Eur Spine J.* 2018;27(suppl 2):229–236.
- 30. Henkelmann J, Denecke T, Pieroh P, et al. Total spine magnetic resonance imaging for detection of multifocal infection in pyogenic

spondylodiscitis: a retrospective observational study. BMC Musculoskelet Disord. 2021;22(1):78.

- Stangenberg M, Mende KC, Mohme M, et al. Influence of microbiological diagnosis on the clinical course of spondylodiscitis. *Infection*. 2021;49(5):1017–1027.
- Cottle L, Riordan T. Infectious spondylodiscitis. J Infect. 2008;56(6): 401–412.
- Madhavan K, Chieng LO, Armstrong VL, Wang MY. Spondylodiscitis in end-stage renal disease: a systematic review. *J Neurosurg Spine*. Published online February 15, 2019. doi:10.3171/2018.9. SPINE18824.
- Perna A, Ricciardi L, Fantoni M, et al. Spontaneous vertebral aspergillosis, the state of art: a systematic literature review. *Neurospine*. 2021;18(1):23–33.
- Kim CJ, Song KH, Jeon JH, et al. A comparative study of pyogenic and tuberculous spondylodiscitis. *Spine (Phila Pa 1976)*. 2010; 35(21):E1096–E1100.
- Pojskić M, Carl B, Schmöckel V, Völlger B, Nimsky C, Saß B. Neurosurgical management and outcome parameters in 237 patients with spondylodiscitis. *Brain Sci.* 2021;11(8):1019.
- Senosain-Leon V, Hidalgo-Benites A, Arriola-Montenegro J, D'Angelo-Piaggio L, Beas R. Invasive pulmonary aspergillosis with Aspergillus vertebral osteomyelitis in an HIV-infected adult: a case report. *Int J STD AIDS*. 2019;30(11):1140–1142.
- Sohn YJ, Yun JH, Yun KW, et al. Aspergillus terreus spondylodiscitis in an immunocompromised child. *Pediatr Infect Dis J.* 2019; 38(2):161–163.
- Husain S, Camargo JF. Invasive Aspergillosis in solid-organ transplant recipients: guidelines from the American Society of Transplantation Infectious Diseases Community of Practice. *Clin Transplant*. 2019;33(9):e13544.
- Minari A, Husni R, Avery RK, et al. The incidence of invasive aspergillosis among solid organ transplant recipients and implications for prophylaxis in lung transplants. *Transpl Infect Dis.* 2002;4(4): 195–200.
- Neofytos D, Chatzis O, Nasioudis D, et al. Epidemiology, risk factors and outcomes of invasive aspergillosis in solid organ transplant recipients in the Swiss Transplant Cohort Study. *Transpl Infect Dis.* 2018;20(4):e12898.
- 42. Patterson TF. Approaches to fungal diagnosis in transplantation. *Transpl Infect Dis.* 1999;1(4):262–272.
- Chamilos G, Kontoyiannis DP. Defining the diagnosis of invasive aspergillosis. *Med Mycol.* 2006;44(suppl 1):S163–S173.
- Chryssanthou E, Klingspor L, Tollemar J, et al. PCR and other nonculture methods for diagnosis of invasive Candida infections in allogeneic bone marrow and solid organ transplant recipients. *Mycoses.* 1999;42(4):239–247.
- 45. Dictar MO, Maiolo E, Alexander B, Jacob N, Verón MT. Mycoses in the transplanted patient. *Med Mycol.* 2000;38(suppl 1):251–258.

#### Disclosures

Dr. Bhatia reported personal fees from Alphatec, Seaspine, Spineart, Difusion, Medacta, and Aurora outside the submitted work. Dr. Lee reported personal fees from Globus outside the submitted work. No other disclosures were reported.

#### **Author Contributions**

Conception and design: Camino-Willhuber, Hatter, Franklin, Brown, Bhatia, Lee. Acquisition of data: Camino-Willhuber, Hatter, Beyer, Franklin, Brown. Analysis and interpretation of data: Hatter, Beyer, Brown, Bhatia, Lee. Drafting the article: Camino-Willhuber, Hatter, Beyer, Franklin, Brown, Bhatia. Critically revising the article: Camino-Willhuber, Hatter, Franklin, Brown, Hashmi, Oh, Bhatia, Lee. Reviewed submitted version of manuscript: Hatter, Beyer, Franklin, Brown, Hashmi, Oh, Bhatia. Approved the final version of the manuscript on behalf of all authors: Camino-Willhuber. Statistical analysis: Hatter, Beyer. Administrative/technical/material support: Bhatia. Study supervision: Camino-Willhuber, Brown, Bhatia, Lee.

#### **Supplemental Information**

**Online-Only Content** 

Supplemental material is available with the online version of the article. *Appendix A.* https://thejns.org/doi/suppl/10.3171/CASE22157.

#### Correspondence

Gaston Camino-Willhuber: University of California, Irvine, CA. gcaminow@hs.uci.edu.