## UCLA UCLA Previously Published Works

### Title

Patent Foramen Ovale and Hypoxemia

### Permalink

https://escholarship.org/uc/item/4ws4v5zb

**Journal** Cardiology in Review, 27(1)

**ISSN** 1061-5377

## Authors

Mojadidi, Mohammad K Ruiz, Juan C Chertoff, Jason <u>et al.</u>

Publication Date

## DOI

10.1097/crd.000000000000205

## **Copyright Information**

This work is made available under the terms of a Creative Commons Attribution License, available at <u>https://creativecommons.org/licenses/by/4.0/</u>

Peer reviewed

## Patent Foramen Ovale and Hypoxemia

Mohammad K. Mojadidi, MD,\* Juan C. Ruiz, MD,† Jason Chertoff, MD,‡ Muhammad O. Zaman, MD,\* Islam Y. Elgendy, MD, FACP, FESC,\* Ahmed N. Mahmoud, MD,\* Mohammad Al-Ani, MD,\* Akram Y. Elgendy, MD,\* Nimesh K. Patel, MD, FACP, FACC,§ Ghanshyam Shantha, MBBS, MPH,¶ Jonathan M. Tobis, MD, FACC, MSCAI, || and Bernhard Meier, MD\*\*

Abstract: Patent foramen ovale (PFO), an embryonic remnant of the fetal circulation, is present in 20-25% of adults. Although recent observational studies and clinical trials have established the link between PFO-mediated right-to-left shunting with cryptogenic stroke and migraine with aura, the role of a PFO in exacerbating hypoxemic medical conditions (ie, sleep apnea, chronic obstructive pulmonary disease, pulmonary hypertension, platypnea-orthodeoxia, pulmonary arteriovenous malformation, high-altitude pulmonary edema, and exercise desaturation) remains less understood. PFOmediated hypoxemia occurs when deoxygenated venous blood from the right atrium enters and mixes with oxygenated arterial blood in the left atrium. Patients with an intracardiac right-to-left shunt may have profound hypoxemia out of proportion to underlying primary lung disease, even in the presence of normal right-sided pressures. The presence of right-to-left cardiac shunting can exacerbate the degree of hypoxemia in patients with underlying pulmonary disorders. In a subset of these patients, percutaneous PFO closure may result in marked improvement in dyspnea and hypoxemia. This review discusses the association between PFO-mediated right-to-left shunting with medical conditions associated with hypoxemia and explores the role of percutaneous PFO closure in alleviating the hypoxemia.

Key Words: patent foramen ovale, hypoxemia, right-to-left shunt, chronic obstructive pulmonary disease, sleep apnea, platypnea–orthodeoxia

(Cardiology in Review 2019;27: 34-40)

During the embryonic period, the foramen ovale acts as a conduit for shunting oxygenated blood from the placenta directly to the fetal systemic circulation<sup>1</sup> by allowing passage of blood from the inferior vena cava into the left atrium, thus bypassing the functionally inert and high-resistance pulmonary circulation. After birth, the decrease in pulmonary vascular resistance within the now aerated lungs and the increase in left atrial pressure lead to functional closure

Copyright © 2018 Wolters Kluwer Health, Inc. All rights reserved. ISSN: 1061-5377/19/2701-0034 DOI: 10.1097/CRD.00000000000205 of the foramen ovale. This normally engenders fusion of the septum primum flap against the septum secundum, forming a solid fossa ovalis. In 20-25% of the population, the foramen remains patent, or more precisely, able to open.<sup>2,3</sup>

Recent observational studies and clinical trials have described the efficacy and safety of percutaneous patent foramen ovale (PFO) closure for secondary prevention of cryptogenic stroke<sup>4-6</sup> and possibly for treating migraine with aura.<sup>7–9</sup> Although the connection between PFO and these neurologic conditions has been established, the role of PFO-mediated right-to-left shunting in exacerbating hypoxemic medical conditions [eg, chronic obstructive pulmonary disease (COPD), platypnea–orthodeoxia (POD), obstructive sleep apnea (OSA)] remains inadequately studied.

### IMAGING ASSESSMENT OF A PFO

Short of an autopsy or confirmation during cardiac surgery, a right heart catheterization with guidewire passage across the atrial septum under fluoroscopy is the most accurate method for diagnosing a PFO.<sup>10</sup> Transesophageal echocardiography (TEE) with agitated saline bubble study is the accepted minimally invasive reference for the detection and quantification of PFO-mediated shunts. TEE allows direct visualization of the atrial septal anatomy and differentiates between a PFO, atrial septal defect, and pulmonary shunt.<sup>11,12</sup> However, a TEE can miss or misdiagnose a PFO in 10% of patients if not complemented by another imaging modality.<sup>13</sup> TEE is limited by its need for sedation, discomfort for the patient, and entails high risk or is contraindicated in various esophageal pathologies. Due to these limitations, a noninvasive screening test is often the first modality of choice, which involves an agitated saline bubble study with a provocative test (typically a prolonged Valsalva maneuver) to detect embolic bubbles at the level of the left atrium [transthoracic echocardiography (TTE)] or the middle cerebral arteries [transcranial Doppler (TCD)].14 TTE with fundamental imaging carries a sensitivity of 46% with improved sensitivity up to 90% using harmonic imaging mode.<sup>15,16</sup> A TCD has a sensitivity of 97% and specificity of 93% when compared with TEE, but is unable to differentiate cardiac from pulmonary shunts.<sup>17</sup> Additionally, TCD is highly sensitive to quantify post-PFO closure residual right-to-left shunting.<sup>18-20</sup> Intracardiac echocardiography may be used to detect a residual shunt at the end of an implantation and is also useful to guide the procedure. Finally, indirect assessment for a right-to-left shunt has been described using ear oximetry measurements; demonstration of arterial oxygen desaturation during the release phase of repetitive Valsalva maneuvers has been found to be a sensitive and safe screening method compared to TEE as the reference<sup>21,22</sup>; however, it still lacks clinical validation. The main difficulty with the methods to diagnose a right-to-left shunt is that none of the current methods are able to quantitate the amount of shunted blood in terms of milliliter per minute.

The degree of intermittent right-to-left shunting can be posture dependent, with an increased contrast bubble load reportedly occurring in 42% of patients in the upright position compared to recumbence.<sup>23</sup> Thus, PFO testing in the upright position may be warranted

From the \*Division of Cardiovascular Medicine, Department of Medicine, University of Florida College of Medicine, Gainesville, FL; †Department of Medicine, Albert Einstein College of Medicine (Jacobi Program), New York, NY; ‡Division of Pulmonary, Critical Care, and Sleep Medicine, University of Florida College of Medicine, Gainesville, FL; \$Division of Cardiovascular Medicine, Virginia Commonwealth University, Richmond, VA; ¶Division of Cardiovascular Medicine, University of Iowa Hospitals and Clinics, Iowa City, 1A; ||Program in Interventional Cardiology, Division of Cardiology, David Geffen School of Medicine, University of California at Los Angeles, Los Angeles, CA; and \*\*Department of Cardiology, University Hospital of Bern, Bern, Switzerland.

Disclosures: Dr. Tobis has served as a consultant for St. Jude Medical and W.L. Gore, and as a proctor for Cardiac Dimensions. Dr. Meier has received speaker fees from Abbott. The other authors have no conflicts of interest to report.

Correspondence: Mohammad K. Mojadidi, MD, Division of Cardiology, Department of Medicine, University of Florida Health, Shands Hospital, 1600 SW Archer Road, P.O. Box 100288, Gainesville, FL 32610. E-mail: mkmojadidi@ gmail.com.

when in doubt, or with inconclusive tests that are obtained in the recumbent position (Fig. 1).

### **PFO AND HYPOXEMIC CONDITIONS**

The association between PFO-facilitated right-to-left shunting and hypoxemia-associated pathologies, such as COPD, POD syndrome, and OSA, has become a subject of recent interest.<sup>3,24-28</sup> PFO-mediated hypoxemia occurs when deoxygenated venous blood from the right atrium passes across the atrial septum and mixes with oxygenated blood in the left atrium. In case reports, patients with an intracardiac right-to-left shunt have been described to have profound hypoxemia out of proportion to underlying primary lung disease,<sup>20-32</sup> even in the presence of normal right-sided pressures.<sup>33</sup> However, it is often difficult to quantitate the relative contribution of the right-toleft shunt in causing a patient's hypoxemia compared to the coexisting pulmonary process.

This review describes the association between PFO-mediated right-to-left shunting with medical conditions that may produce hypoxemia, and explores the role of percutaneous PFO closure in alleviating the hypoxemia.

### Patent Foramen Ovale and Obstructive Sleep Apnea

OSA, present in 20–30% of males and 10–15% of females, is characterized by intermittent upper airway obstruction during sleep caused by the receding tongue and encroachment of the narrow upper airway during breathing, resulting in hypoxemia. Risk factors for OSA include male gender, obesity, diabetes, and hypertension; in addition, OSA is a contributing factor to increased cardiovascular and all-cause mortality.<sup>34,35</sup> The association between PFO and OSA has been a subject of ongoing debate as there have been conflicting results of various studies.

Shanoudy et al<sup>30</sup> described the prevalence of TEE-confirmed PFO in 48 subjects with OSA and 24 controls. The study found a significantly higher prevalence of PFO in the OSA group (69% vs 17%; P < 0.0001). Although the patients' baseline oxygen saturation was similar in both groups, provocation with Valsalva maneuver

resulted in a significant decrease in O<sub>2</sub> saturation only in those who had a PFO  $-2.4\% \pm 1.5\%$  versus  $-1.3\% \pm 0.6\%$ ; P = 0.007; one third of patients had a >4 SD drop in O<sub>2</sub> saturation.<sup>30</sup> Shaik et al<sup>36</sup> demonstrated a higher prevalence of larger right-to-left shunts (18% vs 6%; P = 0.049), with increased oxygen desaturation index (ODI)/ apnea–hypopnea index (AHI) in those with a clinically significant shunt (1.05 vs 0.86; P = 0.004).<sup>36</sup>

A larger study involving 100 patients with OSA and 200 gender- and age-matched controls found a 2.2 times higher prevalence of right-to-left shunt in OSA patients using TCD (42% vs 19%; P< 0.0001). The study found that patients with a right-to-left shunt had a higher ODI/AHI ratio (P < 0.0001), which is a measure of the severity of hypoxemia for the degree of OSA.<sup>26</sup> Hypoxemia due to the apnea is thought to lead to increased pulmonary arteriolar resistance and a transient elevation in pulmonary artery pressure. In the presence of a PFO, the increased right-sided pressure opens the foramen ovale flap, increasing the right-to-left shunt, and therefore exacerbating hypoxemia. Because OSA patients with PFO were younger and had less hypertension, it was hypothesized that patients become symptomatic at an earlier OSA disease stage due to more prominent hypoxemia at a similar level of OSA dysfunction when compared to those without a right-to-left shunt.

A number of mechanisms can lead to increased right-to-left shunting across a PFO in OSA patients. Pulmonary hypertension complicates 15–20% of patients with OSA, often predisposed by intermittent obstructive ventilation causing hypoxemia and hypercapnia.<sup>37</sup> Forced breathing against an obstructed upper airway can cause large fluctuations in intrathoracic pressure, resulting in negative pleural pressures and pulsus paradoxus with leftward bulging of the atrial septum.<sup>38</sup> Additionally, recurrent hypoxemia can result in reflex pulmonary vasoconstriction, which can subsequently cause long-term modification of the pulmonary vasculature and chronic pulmonary hypertension. Acute increases in pulmonary pressures during episodes of OSA may lead to transient reversal of the interatrial pressure gradient, triggering right-to-left shunting across a PFO.<sup>39,40</sup> One study found no significant PFO-mediated shunting in

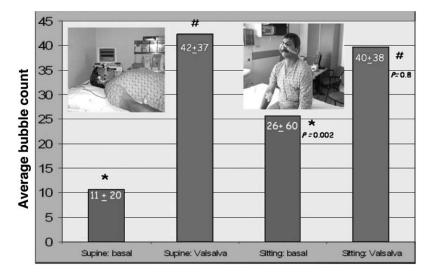

**FIGURE 1.** Posture dependence of right-to-left shunting across the patent foramen ovale. The graph demonstrates an increase in average bubble counts from the supine to sitting position during normal breathing (TCD bubble count from  $11\pm20$  to  $26\pm60$ ; P = 0.002) but minimal change from the supine to sitting position during Valsalva provocation (TCD bubble count from  $42\pm37$  to  $40\pm38$ ; P = 0.8).<sup>23</sup> A patient is visualized wearing a modified TCD headset that attaches bitemporal ultrasound probes, with bubble study performed in the supine (left image of patient) and sitting (right image of patient) positions. Image based on study by Caputi et al.<sup>23</sup> TCD indicates transcranial Doppler.

OSA patients while they were awake, but significant shunting during apneic episodes of sleep.  $^{\rm 40}$ 

Pinet et al<sup>41</sup> demonstrated cessation of baseline right-to-left shunting in an OSA patient who had a large PFO after treatment with continuous positive airway pressure; shunting only remained with provocative Valsalva maneuvers. This case is consistent with the understanding that recurrent apneic episodes during sleep result in chronic hemodynamic changes of the pulmonary vasculature, causing more right-to-left shunting in OSA patients who also have a PFO.<sup>42</sup>

A number of case reports have described improved symptoms of OSA and decreases in apnea and hypopnea episodes after PFO closure. Silver et al<sup>37</sup> reported a significant improvement in symptoms and a decrease in apneic episodes on polysomnography in a 51-yearold male who underwent percutaneous PFO closure for secondary prevention of ischemic stroke. This relief could not be explained by lifestyle, weight, or medication changes. Other case reports have demonstrated marked improvements in fatigue, daytime sleep habits, and exercise after PFO closure.43 In a nonrandomized observational study, Rimoldi et al<sup>28</sup> assessed 40 patients with a new diagnosis of OSA. A PFO was present in 35% (14/40) of OSA patients and all underwent PFO closure. Compared to the controls, PFO closure substantially ameliorated the AHI ( $\Delta$ AHI,  $-7.9 \pm 10.4$  vs  $+4.7 \pm 13.1$ events per hour; P = 0.0009) and the ODI ( $\Delta$ ODI,  $-7.6 \pm 16.6$  vs  $+7.6 \pm 17.0$  events per hour; P = 0.01). Additionally, fewer patients had severe OSA after closure (79% vs 21%; P = 0.007). Although remaining unchanged in the control group, patients who underwent PFO closure had improvement in cardiovascular parameters, including the brachial artery flow-mediated vasodilation, carotid artery stiffness, nocturnal systolic and diastolic blood pressure (-7 mm Hg, P = 0.009 and -3 mm Hg, P = 0.04, respectively), left ventricular diastolic function, and nocturnal blood pressure dipping. The study concluded that in OSA patients, PFO closure improves sleep-disordered breathing and nocturnal oxygenation, which in turn improves endothelial function and vascular stiffening, with additional benefits of decreased nighttime blood pressure and improvement in left ventricular diastolic function.

# Patent Foramen Ovale and Chronic Obstructive Pulmonary Disease

A number of studies have evaluated the prevalence of PFO in patients with COPD, and the added effect of PFO on hypoxemia and patients' functional status. PFO has been found to occur in 44–54% of patients with COPD.<sup>28,29,44-47</sup> However, not all of the studies have found a statistically higher prevalence of PFO in COPD patients compared to controls.<sup>44</sup> The prevalence obtained can vary depending on the diagnostic method employed (TCD vs TTE), and the different criteria used for diagnosing a right-to-left shunt. TCD may be limited in assessing the presence of a PFO in COPD patients given its inherent inability to distinguish intracardiac from transpulmonary shunts.<sup>24</sup>

Using TEE bubble studies with provocative maneuvers (Valsalva and cough), Soliman et al<sup>29</sup> first described a 2-fold increased prevalence of PFO in severe COPD patients compared to a control group. Half of these patients had transient arterial oxygen desaturations, the severity of which correlated with the severity of pulmonary hypertension. Another study also found a higher prevalence of PFO in COPD patients compared to controls as assessed by TTE bubble studies.<sup>46</sup> The authors demonstrated that COPD patients with a PFO had a lower arterial oxygen saturation, a reduced 6-minute walk test duration, and a longer disease course compared to COPD patients without a PFO.

Martolini et al $^{45}$  studied patients enrolled in the Global Initiative for Chronic Obstructive Lung Disease (GOLD) stage II COPD

study to evaluate the influence of PFO on oxygenation and exercise capacity. PFO was identified in 12/22 (54%) of patients using TCD. Although the study found a higher prevalence of right-to-left shunts in COPD patients versus the general population, those with a shunt did not have less exercise capacity or 6-minute walk test duration compared to patients without a shunt. Although it was demonstrated that right-to-left shunting increased with exercise, the presence of a PFO had no functional implications. The study was limited by a small sample size, few patients with large shunts, and an absence of controls.

### **PFO and Pulmonary Hypertension**

In patients with COPD, chronic ventilation-perfusion mismatch can lead to hypoxia-induced pulmonary vasoconstriction and pulmonary hypertension.<sup>48-50</sup> Pulmonary hypertension complicates up to 33% of patients with COPD.<sup>51,52</sup> The development of pulmonary hypertension can then lead to an increase in right atrial pressure that may reverse the interatrial pressure gradient, promote PFO-mediated right-to-left shunting, and exacerbate underlying hypoxemia.<sup>53-56</sup> Thus, the presence of a PFO may be associated with worsening of dyspnea and hypoxemia with progression of pulmonary hypertension in COPD patients. Studies have found that PFO-mediated rightto-left shunting can be decreased with certain medications such as inhaled nitric oxide, supplemental oxygen, and phosphodiesterase 5 inhibitors, which target hypoxia-driven vasoconstriction and pulmonary hypertension.<sup>25,56</sup>

Nootens et al<sup>3</sup> found no difference in the prevalence of PFO, 5-year survival, and exercise tolerance in pulmonary hypertension patients compared to the general population. In fact, it is hypothesized that a right-to-left shunt may be necessary to relieve excessive pulmonary artery pressures in patients with pulmonary hypertension. A PFO can function as a pop-off valve to unload the pressure overload from the right atrium and right ventricle; in certain conditions (e.g. Eisenmenger syndrome), PFO closure can lead to worsening of symptoms and clinical decline. In experimental models, Austen et al<sup>57</sup> observed this phenomenon where a right-to-left shunt was created by an atrial septostomy in dogs with right ventricular hypertension. Clinical improvement was observed in some studies where patients with severe pulmonary hypertension had an iatrogenic right-to-left shunt created via an atrial septostomy.58-61 Due to these observations, some clinicians advocate hemodynamic monitoring of patients undergoing PFO or atrial septal defect closure with occluder devices; this includes placing the occluder device without releasing it to monitor intracardiac pressures and hemodynamic stability for a limited amount of time. If hemodynamic parameters remain unchanged after 15 minutes, the device can be released and closure finalized; if the right atrial pressure increases, the device should be retrieved or fenestrated, which gives time for the right heart to adjust to the increased volume load.<sup>62</sup> Although atrial septostomy can be used as a potential salvage option for pulmonary arterial hypertension (World Health Organization group I), it is not considered an option for pulmonary hypertension patients with underlying hypoxemic lung disease (World Health Organization group III) as their already profound hypoxemia from lung disease cannot tolerate the admixture of deoxygenated blood with the arterial circulation.

## Percutaneous PFO Closure for Various Chronic Pulmonary Diseases

Although it has been shown that PFO-mediated right-to-left shunting, especially in the presence of pulmonary hypertension, may worsen hypoxemia in COPD patients, the benefit of percutaneous PFO closure remains controversial. To date, only small studies have been undertaken with conflicting results. One study investigated 10 patients with severe pulmonary hypertension who underwent

percutaneous PFO closure due to significant hypoxemia. The pathology of pulmonary disease varied from sarcoidosis to obesity hypoventilation syndrome and thromboembolic pulmonary disease. The study found a marked improvement in hypoxemia immediately after PFO closure (mean arterial oxygen saturation improved from  $87\% \pm 7\%$  to 96%  $\pm$  3%; P = 0.002).<sup>53</sup> In a larger retrospective study,<sup>63</sup> 97 patients with different chronic pulmonary diseases (ie, COPD, interstitial lung disease, reactive airway disease, OSA, or sarcoidosis) underwent percutaneous PFO closure; postclosure, over half the patients had a  $\geq 1$ New York Heart Association (NYHA) functional class improvement (P < 0.001) with 34% of patients having significantly reduced oxygen requirement, including 4 patients who no longer needed oxygen (P < 0.001). In another single-center observational study of 50 diverse consecutive patients (including those with COPD, OSA, or pulmonary hypertension)<sup>64</sup> with newly diagnosed PFO, exerciseinduced hypoxemia was found in one third of patients. PFO closure improved oxygen saturation by an average of  $10.1\% \pm 4.2\%$ (P < 0.001), with improvement in NYHA functional class by a median of 1.5 classes (interquartile range, 0.75-2.00; P < 0.008).

In contrast, El Tahlawi et al<sup>48</sup> performed an observational retrospective study that showed different results with PFO closure in 9 patients with various chronic lung diseases (ie, 5 with COPD, 2 with pneumoconiosis, 1 with interstitial pulmonary disease, and 1 with chronic thromboembolic pulmonary disease), and found no significant improvement in NYHA functional class after PFO closure.

### PFO and Platypnea-Orthodeoxia Syndrome

POD is a rare clinical condition characterized by positional dyspnea (platypnea) and hypoxemia that is made worse by standing or sitting upright (orthodeoxia) and improves in the recumbent position.<sup>27</sup> Initially, the terms platypnea and orthodeoxia were used to represent what were thought to be different conditions, but in 1969, Altman and Robbins<sup>61</sup> combined the 2 to represent a cluster of rare syndromes thought to be derived from a common root. POD is usually caused by intracardiac right-to-left shunting through a PFO or atrial septal defect, but may also occur due to ventilation-perfusion mismatch in severe pulmonary disorders and chronic liver disease. It is thought that age-related anatomical changes such as elongation of the aorta, atrial septum stretching, and diaphragmatic paralysis yield increased right-to-left shunting through a preexisting PFO by altering the anatomical orientation or opening height of the PFO; this, in turn, results in significant arterial desaturation in the upright position. 65,66 Such anatomical changes that exacerbate right-to-left shunting across a preexisting PFO have been described after certain surgeries such as pneumonectomy<sup>67</sup> or upper abdominal surgery (eg, laparoscopic Nissen fundoplication or cholecystectomy). The anatomical change may be due to a new right hemidiaphragmatic paralysis.<sup>67–69</sup> These cases emphasize the importance of considering PFO-mediated right-to-left shunting in the setting of postoperative dyspnea and hypoxemia in patients with normal right-sided pressures and radiologic findings.

Due to the rarity of POD, most studies showing therapeutic benefit of PFO closure have been limited to case reports and case series. The long-term relief of symptoms in 8 POD patients who underwent PFO closure was described in 1995.<sup>70</sup> Later, Blanche et al<sup>71</sup> reported 5 patients with POD who underwent successful PFO closure with immediate and sustained improvement in symptoms and oxygenation (oxygen saturation increased from  $83\% \pm 3\%$  to  $93\% \pm 2\%$ ). A larger observational study investigated the effect of PFO closure in 17 POD patients who were followed for up to 1 year.<sup>27</sup> Percutaneous PFO closure improved or completely resolved orthostatic hypoxemia and dyspnea in 11/17 (65%) patients who had POD (upright SaO<sub>2</sub> increased from 76% ± 5% to 92% ± 8%; *P* < 0.0001). It was observed that patients who did not experience improvement had coexisting primary lung disease with severe pulmonary hypertension

(mean pulmonary pressure, >50 mm Hg). Most recently, Shah et al<sup>72</sup> demonstrated an average of 14% increase in  $O_2$  saturation in 52 patients with POD after PFO closure.

### PFO and Pulmonary Arteriovenous Malformation

Pulmonary arteriovenous malformations are abnormal communications between a pulmonary artery and vein. They are linked to hereditary hemorrhagic telangiectasia where growth of these malformations is stimulated by vascular endothelial growth factor.

Kijima et al<sup>73</sup> reported a case of a 71-year-old woman with a history of 2 strokes, who, after PFO closure, had a residual right-to-left shunt on intracardiac echocardiography. Further assessment revealed a large pulmonary arteriovenous malformation that was subsequently closed using an Amplatzer Vascular Plug IV (Abbott, Chicago, IL). Similar cases of coexisting PFO and pulmonary arteriovenous malformations have been reported in other patients who presented with ischemic stroke or profound hypoxemia.<sup>74-76</sup> Such reports illustrate that both a PFO and pulmonary arteriovenous malformations may cause substantial right-to-left shunting and that the 2 can occur together.

### PFO and High-Altitude Pulmonary Edema

A patient with a PFO may experience pulmonary vasoconstriction when in the hypoxic environment of high altitude, leading to increased right-sided pressures and exacerbation of the right-toleft shunt, which produces more hypoxemia, altered alveolar-arterial gradients, and capillary leakage resulting in pulmonary edema. Allemann et al32 reported that compared to resistant mountain climbers, those who had a history of high-altitude pulmonary edema had a 4-fold increased incidence of TEE-confirmed PFO [56% vs 11%, P = 0.004 when measured at lower altitudes (550 m) and 69% vs 16% at high altitude (4559 m), P = 0.001]. Patients with a large PFO had more severe arterial hypoxemia (mean O<sub>2</sub> saturation, 73% vs 83%; P = 0.001). In patients with a history of high-altitude pulmonary edema who had a PFO, the size of the shunt directly correlated with the severity of hypoxemia. Although there is a paucity of data on percutaneous PFO closure for treating high-altitude pulmonary edema, it is hypothesized that some patients may have relief of symptoms and hypoxemia by eliminating the right-to-left shunt.<sup>32,33</sup>

#### PFO and Exercise Desaturation

A recent report described a 56-year-old physically active patient who participated in deep-sea diving; he was worked up for recurrent decompression illness and found to have a PFO. He also had been experiencing increased dyspnea during exercise. After percutaneous PFO closure with a 25-mm Amplatzer occluder (Abbott, Chicago, IL), exercise capacity with jogging improved immediately and durably, and diving subsequently remained uneventful.<sup>77</sup>

In a prospective single-center study, 50 patients with newly diagnosed PFO underwent uniform assessment for arterial oxygen saturation using pulse oximetry during postural changes and exercise (stair climbing).<sup>63</sup> Exercise-induced hypoxemia (defined as desaturation of at least 8% from baseline, or to a level <90%) was found in 34% (17/50) of patients. PFO closure improved oxygen saturation (average increase of  $10.1\% \pm 4.2\%$ ; P < 0.001) and NYHA functional class by a median of 1.5 classes (interquartile range, 0.75–2.00; P < 0.008). Although positional hypoxemia (such as in patients with POD) and exercise desaturation had been described in previous anecdotal reports (Fig. 2), this observational study suggested that exercise-induced hypoxemia may be much more common than previously thought, as the investigators found it in every third patient with a PFO.

### CONCLUSIONS AND OUTLOOK

The presence of right-to-left shunting can exacerbate the degree of hypoxemia in patients with underlying pulmonary

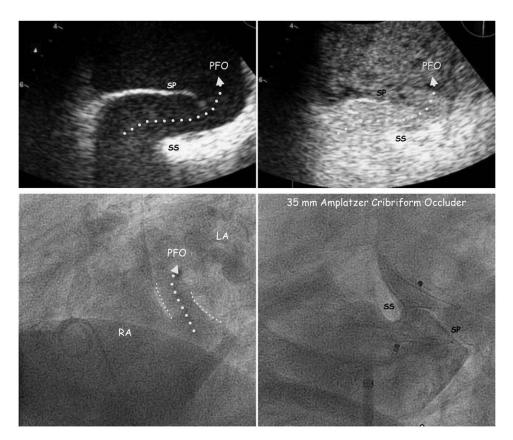

**FIGURE 2.** TEE images of a 67-year-old man with a large PFO canal (top left), with agitated saline bubble study demonstrating a significant right-to-left shunt (top right). The patient had a 1-year history of progressive exercise intolerance due to arterial oxygen desaturation. He underwent PFO closure with a 35-mm Amplatzer Cribriform occluder with immediate and sustained resolution of exercise intolerance. TEE at 6 months showed a well-seated occluder device with minimal residual shunting. Fluoro-scopic images of the PFO canal pre- (bottom left) and postclosure (bottom right) are demonstrated. LA indicates left atrium; PFO, patent foramen ovale; RA, right atrium; SP, septum primum; SS, septum secundum; TEE, transesophageal echocardiography.

disorders. In a subset of these patients, especially in the absence of severe pulmonary hypertension, percutaneous PFO closure may result in marked improvement in dyspnea and hypoxemia. Although a PFO is present in 20–25% of the general population and most individuals remain asymptomatic,<sup>2,3</sup> anatomic and physiologic changes may increase right-to-left shunting which results in more severe hypoxemia. Internists, pulmonologists, and cardiologists should be aware of the link between right-to-left shunting and hypoxemia, as cessation of the shunt may result in decreased oxygen requirement, improvement of symptoms, and overall quality of life.<sup>27,37,43,77</sup>

Current randomized clinical trials do not exist to evaluate the effect of PFO closure in hypoxemic medical conditions. The PFO Closure for Obstructive Sleep Apnea (PCOSA 1) trial (NCT02771561) is studying PFO closure in patients with OSA in the United Kingdom and was scheduled to finish data collection in December of 2017. The Decompression Sickness in Divers With or Without Patent Foramen Ovale (DIVER-PFO) trial (NCT02432131) is investigating the incidence of decompression sickness in divers with or without a PFO. It is unlikely that a randomized trial will be performed to evaluate the effect of PFO closure in patients with POD, given the rarity of this syndrome. The link between PFO closure and associated clinical problems has resurged as a topic of interest with results of randomized clinical trials for stroke or migraine,<sup>4–6,8,78</sup> meta-analyses,<sup>79,80–83</sup> and observational studies on patients with migraine<sup>7,9</sup> or patients undergoing surgery.<sup>84</sup> These studies demonstrate that percutaneous PFO closure improves symptoms and reduces stroke in selected patients. This evokes the hypothesis that closure of a PFO for hypoxemia may convey collateral benefits such as reduced risk of paradoxical cerebral events.

### REFERENCES

- Rudolph AM. Congenital Diseases of the Heart: Clinical-Physiologic Considerations in Diagnosis and Management. Chicago, IL: Year Book Medical Publishers; 1974.
- Hagen PT, Scholz DG, Edwards WD. Incidence and size of patent foramen ovale during the first 10 decades of life: an autopsy study of 965 normal hearts. *Mayo Clin Proc.* 1984;59:17–20.
- Nootens MT, Berarducci LA, Kaufmann E, et al. The prevalence and significance of a patent foramen ovale in pulmonary hypertension. *Chest.* 1993;104:1673–1675.
- Saver JL, Carroll JD, Thaler DE, et al; RESPECT Investigators. Long-term outcomes of patent foramen ovale closure or medical therapy after stroke. N Engl J Med. 2017;377:1022–1032.
- Søndergaard L, Kasner SE, Rhodes JF, et al; Gore REDUCE Clinical Study Investigators. Patent foramen ovale closure or antiplatelet therapy for cryptogenic stroke. N Engl J Med. 2017;377:1033–1042.
- Mas JL, Derumeaux G, Guillon B, et al; CLOSE Investigators. Patent foramen ovale closure or anticoagulation vs. antiplatelets after stroke. N Engl J Med. 2017;377:1011–1021.
- Khessali H, Mojadidi MK, Gevorgyan R, et al. The effect of patent foramen ovale closure on visual aura without headache or typical aura with migraine headache. *JACC Cardiovasc Interv*. 2012;5:682–687.

- Mattle HP, Evers S, Hildick-Smith D, et al. Percutaneous closure of patent foramen ovale in migraine with aura, a randomized controlled trial. *Eur Heart* J. 2016;37:2029–2036.
- Mojadidi MK, Dave N, Gevorgyan R, et al. The association of patent foramen ovale and migraine headache. In: Amin Z, Tobis J, Sievert H, et al, eds. *Patent Foramen Ovale*. London: Springer; 2015:81–94.
- Mahmoud AN, Elgendy IY, Agarwal N, et al. Identification and quantification of patent foramen ovale-mediated shunts: echocardiography and transcranial Doppler. *Interv Cardiol Clin.* 2017;6:495–504.
- Mojadidi MK, Mahmoud AN, Elgendy IY, et al. Transesophageal echocardiography for the detection of patent foramen ovale. JAm Soc Echocardiogr. 2017;30:933–934.
- de Belder MA, Tourikis L, Griffith M, et al. Transesophageal contrast echocardiography and color flow mapping: methods of choice for the detection of shunts at the atrial level? *Am Heart J*. 1992;124:1545–1550.
- Mojadidi MK, Bogush N, Caceres JD, et al. Diagnostic accuracy of transesophageal echocardiogram for the detection of patent foramen ovale: a metaanalysis. *Echocardiography*. 2014;31:752–758.
- 14. Taramasso M, Nietlispach F, Maisano F, et al. Patent foramen ovale: indications for closure and techniques. *EuroIntervention*. 2016;12(suppl X):X7–X12.
- Mojadidi MK, Winoker JS, Roberts SC, et al. Accuracy of conventional transthoracic echocardiography for the diagnosis of intracardiac rightto-left shunt: a meta-analysis of prospective studies. *Echocardiography*. 2014;31:1036–1048.
- Mojadidi MK, Winoker JS, Roberts SC, et al. Two-dimensional echocardiography using second harmonic imaging for the diagnosis of intracardiac rightto-left shunt: a meta-analysis of prospective studies. *Int J Cardiovasc Imaging*. 2014;30:911–923.
- Mojadidi MK, Roberts SC, Winoker JS, et al. Accuracy of transcranial Doppler for the diagnosis of intracardiac right-to-left shunt: a bivariate metaanalysis of prospective studies. *JACC Cardiovasc Imaging*. 2014;7:236–250.
- Mojadidi MK, Gevorgyan R, Tobis JM. A comparison of methods to detect and quantitate PFO: TCD, TTE, ICE and TEE. In: Amin Z, Tobis J, Sievert H, et al, eds. *Patent Foramen Ovale*. London: Springer; 2015:55–65.
- Mojadidi MK, Zhang L, Chugh Y, et al. Transcranial Doppler: does addition of blood to agitated saline affect sensitivity for detecting cardiac right-to-left shunt? *Echocardiography*. 2016;33:1219–1227.
- Marchese N, Pacilli MA, Inchingolo V, et al. Residual shunt after percutaneous closure of patent foramen ovale with AMPLATZER occluder devices - influence of anatomic features: a transcranial Doppler and intracardiac echocardiography study. *EuroIntervention*. 2013;9:382–388.
- Karttunen V, Ventilä M, Ikäheimo M, et al. Ear oximetry: a noninvasive method for detection of patent foramen ovale: a study comparing dye dilution method and oximetry with contrast transesophageal echocardiography. *Stroke*. 2001;32:448–453.
- Billinger M, Schwerzmann M, Rutishauser W, et al. Patent foramen ovale screening by ear oximetry in divers. *Am J Cardiol*. 2013;111:286–290.
- Caputi L, Carriero MR, Parati EA, et al. Postural dependency of right to left shunt: role of contrast-enhanced transcranial Doppler and its potential clinical implications. *Stroke*. 2008;39:2380–2381.
- Tobis JM, Narasimha D, Abudayyeh I. Patent foramen ovale closure for hypoxemia. *Interv Cardiol Clin.* 2017;6:547–554.
- Layoun ME, Aboulhosn JA, Tobis JM. Potential role of patent foramen ovale in exacerbating hypoxemia in chronic pulmonary disease. *Tex Heart Inst J*. 2017;44:189–197.
- Mojadidi MK, Bokhoor PI, Gevorgyan R, et al. Sleep apnea in patients with and without a right-to-left shunt. J Clin Sleep Med. 2015;11:1299–1304.
- Mojadidi MK, Gevorgyan R, Noureddin N, et al. The effect of patent foramen ovale closure in patients with platypnea-orthodeoxia syndrome. *Catheter Cardiovasc Interv.* 2015;86:701–707.
- Rimoldi SF, Ott S, Rexhaj E, et al. Patent foramen ovale closure in obstructive sleep apnea improves blood pressure and cardiovascular function. *Hypertension*. 2015;66:1050–1057.
- Soliman A, Shanoudy H, Liu J, et al. Increased prevalence of patent foramen ovale in patients with severe chronic obstructive pulmonary disease. *J Am Soc Echocardiogr*. 1999;12:99–105.
- Shanoudy H, Soliman A, Raggi P, et al. Prevalence of patent foramen ovale and its contribution to hypoxemia in patients with obstructive sleep apnea. *Chest.* 1998;113:91–96.
- Kasper W, Geibel A, Tiede N, et al. Patent foramen ovale in patients with haemodynamically significant pulmonary embolism. *Lancet*. 1992;340:561–564.
- Allemann Y, Hutter D, Lipp E, et al. Patent foramen ovale and high-altitude pulmonary edema. JAMA. 2006;296:2954–2958.

- 33. Godart F, Rey C, Prat A, et al. Atrial right-to-left shunting causing severe hypoxaemia despite normal right-sided pressures. Report of 11 consecutive cases corrected by percutaneous closure. *Eur Heart J.* 2000;21:483–489.
- Young T, Palta M, Dempsey J, et al. Burden of sleep apnea: rationale, design, and major findings of the Wisconsin Sleep Cohort study. WMJ. 2009;108:246–249.
- Peppard PE, Young T, Barnet JH, et al. Increased prevalence of sleep-disordered breathing in adults. *Am J Epidemiol.* 2013;177:1006–1014.
- Shaikh ZF, Jaye J, Ward N, et al. Patent foramen ovale in severe obstructive sleep apnea: clinical features and effects of closure. *Chest*. 2013;143:56–63.
- Silver B, Greenbaum A, McCarthy S. Improvement in sleep apnea associated with closure of a patent foramen ovale. J Clin Sleep Med. 2007;3:295–296.
- Iwase N, Kikuchi Y, Hida W, et al. Effects of repetitive airway obstruction on O<sub>2</sub> saturation and systemic and pulmonary arterial pressure in anesthetized dogs. *Am Rev Respir Dis.* 1992;146:1402–1410.
- Schäfer H, Hasper E, Ewig S, et al. Pulmonary haemodynamics in obstructive sleep apnoea: time course and associated factors. *Eur Respir J*. 1998;12:679–684.
- Beelke M, Angeli S, Del Sette M, et al. Obstructive sleep apnea can be provocative for right-to-left shunting through a patent foramen ovale. *Sleep*. 2002;25:856–862.
- Pinet C, Orehek J. CPAP suppression of awake right-to-left shunting through patent foramen ovale in a patient with obstructive sleep apnoea. *Thorax*. 2005;60:880–881.
- Beelke M, Angeli S, Del Sette M, et al. Prevalence of patent foramen ovale in subjects with obstructive sleep apnea: a transcranial Doppler ultrasound study. *Sleep Med.* 2003;4:219–223.
- Chung F, Liao P, Elsaid H, et al. Oxygen desaturation index from nocturnal oximetry: a sensitive and specific tool to detect sleep-disordered breathing in surgical patients. *Anesth Analg.* 2012;114:993–1000.
- Shaikh ZF, Kelly JL, Shrikrishna D, et al. Patent foramen ovale is not associated with hypoxemia in severe chronic obstructive pulmonary disease and does not impair exercise performance. *Am J Respir Crit Care Med*. 2014;189:540–547.
- Martolini D, Tanner R, Davey C, et al. Significance of patent foramen ovale in patients with GOLD stage II chronic obstructive pulmonary disease (COPD). *Chronic Obstr Pulm Dis.* 2014;1:185–192.
- Hacievliyagil SS, Gunen H, Kosar FM, et al. Prevalence and clinical significance of a patent foramen ovale in patients with chronic obstructive pulmonary disease. *Respir Med.* 2006;100:903–910.
- Kilic H, Balci MM, Aksoy MN, et al. Patent foramen ovale among patients with mild chronic obstructive pulmonary disease and unexplained hypoxia. *Echocardiography*. 2010;27:687–690.
- El Tahlawi M, Jop B, Bonello B, et al. Should we close hypoxaemic patent foramen ovale and interatrial shunts on a systematic basis? *Arch Cardiovasc Dis.* 2009;102:755–759.
- Marshall C, Marshall B. Site and sensitivity for stimulation of hypoxic pulmonary vasoconstriction. J Appl Physiol Respir Environ Exerc Physiol. 1983;55:711–716.
- Moudgil R, Michelakis ED, Archer SL. Hypoxic pulmonary vasoconstriction. J Appl Physiol (1985). 2005;98:390–403.
- Elwing J, Panos RJ. Pulmonary hypertension associated with COPD. Int J Chron Obstruct Pulmon Dis. 2008;3:55–70.
- Renzetti AD Jr, McClement JH, Litt BD. The Veterans Administration cooperative study of pulmonary function. 3. Mortality in relation to respiratory function in chronic obstructive pulmonary disease. *Am J Med.* 1966;41:115–129.
- Ilkhanoff L, Naidu SS, Rohatgi S, et al. Transcatheter device closure of interatrial septal defects in patients with hypoxia. J Interv Cardiol. 2005;18:227–232.
- Jones NL, Burrows B, Fletcher CM. Serial studies of 100 patients with chronic airway obstruction in London and Chicago. *Thorax*. 1967;22:327–335.
- Cheng TO. Mechanisms of platypnea-orthodeoxia: what causes water to flow uphill? *Circulation*. 2002;105:e47.
- Fenster BE, Carroll JD. Patent foramen ovale in COPD and hypoxia: innocent bystander or novel therapeutic target? *Chronic Obstr Pulm Dis.* 2014;1:151–154.
- Austen WG, Morrow AG, Berry WB. Experimental studies of the surgical treatment of primary pulmonary hypertension. *J Thorac Cardiovasc Surg.* 1964;48:448–455.
- Nihill MR, O'Laughlin MP, Mullins CE. Effects of atrial septostomy in patients with terminal cor pulmonale due to pulmonary vascular disease. *Cathet Cardiovasc Diagn*. 1991;24:166–172.
- Collins TJ, Moore JW, Kirby WC. Atrial septostomy for pulmonary hypertension. Am Heart J. 1988;116:873–874.

- Hausknecht MJ, Sims RE, Nihill MR, et al. Successful palliation of primary pulmonary hypertension by atrial septostomy. *Am J Cardiol*. 1990;65:1045–1046.
- Altman M, Robin ED. Platypnea (diffuse zone I phenomenon?). N Engl J Med. 1969;281:1347–1348.
- 62. Holzer R, Cao QL, Hijazi ZM. Closure of a moderately large atrial septal defect with a self-fabricated fenestrated Amplatzer septal occluder in an 85-year-old patient with reduced diastolic elasticity of the left ventricle. *Catheter Cardiovasc Interv*. 2005;64:513–518.
- Fenster BE, Nguyen BH, Buckner JK, et al. Effectiveness of percutaneous closure of patent foramen ovale for hypoxemia. *Am J Cardiol*. 2013;112:1258–1262.
- Devendra GP, Rane AA, Krasuski RA. Provoked exercise desaturation in patent foramen ovale and impact of percutaneous closure. *JACC Cardiovasc Interv*. 2012;5:416–419.
- Mojadidi MK, Christia P, Salamon J, et al. Patent foramen ovale: unanswered questions. *Eur J Intern Med.* 2015;26:743–751.
- Yoshida S, Nambu S, Matsubara T, et al. Platypnea-orthodeoxia syndrome: insight of mechanism from imaging. J Am Coll Cardiol. 2013;62:e15.
- Bakris NC, Siddiqi AJ, Fraser CD Jr, et al. Right-to-left interatrial shunt after pneumonectomy. *Ann Thorac Surg.* 1997;63:198–201.
- Hovnanians N, Mojadidi MK, Brandt JC, et al. Platypnea-orthodeoxia syndrome: from gastroesophageal reflux to hypoxemia. *Am J Med*. 2016;129:e15–e16.
- Trankle CR, Bhardwaj HL, Paulsen WHJ, et al. Hypoxemia due to patent foramen ovale in the setting of new right hemidiaphragmatic paralysis. JACC Cardiovasc Interv. 2017;10:e195–e197.
- Landzberg MJ, Sloss LJ, Faherty CE, et al. Orthodeoxia-platypnea due to intracardiac shunting-relief with transcatheter double umbrella closure. *Cathet Cardiovasc Diagn*. 1995;36:247–250.
- Blanche C, Noble S, Roffi M, et al. Platypnea-orthodeoxia syndrome in the elderly treated by percutaneous patent foramen ovale closure: a case series and literature review. *Eur J Intern Med.* 2013;24:813–817.
- Shah AH, Osten M, Leventhal A, et al. Percutaneous intervention to treat platypnea-orthodeoxia syndrome: the Toronto experience. *JACC Cardiovasc Interv*. 2016;9:1928–1938.

- Kijima Y, Rafique AM, Tobis JM. Patent foramen ovale combined with pulmonary arteriovenous malformation. JACC Cardiovasc Interv. 2016;9:2169–2171.
- Schussler JM, Phillips SD, Anwar A. Pulmonary arteriovenous fistula discovered after percutaneous patent foramen ovale closure in a 27-year-old woman. *J Invasive Cardiol*. 2003;15:527–529.
- Renjen PN, Chaudhari D, Meman M. An unusual combination of patent foramen ovale with pulmonary arteriovenous malformation in a young patient with stroke. *Neurol India*. 2017;65:891–892.
- Sabiniewicz R, Wozniak-Mielczarek L. Paradoxical brain embolism, not only from a patent foramen ovale. JACC Cardiovasc Interv. 2017;10:307.
- Meier B. Some air for closure of the patent foramen ovale. JACC Cardiovasc Interv. 2012;5:420–421.
- Tobis JM, Charles A, Silberstein SD, et al. Percutaneous closure of patent foramen ovale in patients with migraine: the PREMIUM trial. *J Am Coll Cardiol.* 2017;70:2766–2774.
- Mahmoud AN, Mentias A, Elgendy AY, et al. Migraine and the risk of cardiovascular and cerebrovascular events: a meta-analysis of 16 cohort studies including 1,151,407 subjects. *BMJ Open*. 2018;8:e020498.
- Mojadidi MK, Elgendy AY, Elgendy IY, et al. Transcatheter patent foramen ovale closure after cryptogenic stroke: an updated meta-analysis of randomized trials. *JACC Cardiovasc Interv.* 2017;10:2228–2230.
- Mojadidi MK, Zaman MO, Elgendy IY, et al. Cryptogenic stroke and patent foramen ovale. JAm Coll Cardiol. 2018;71:1035–1043.
- Shah R, Nayyar M, Jovin IS, et al. Device closure versus medical therapy alone for patent foramen ovale in patients with cryptogenic stroke: a systematic review and meta-analysis. *Ann Intern Med.* 2018;168:335–342.
- De Rosa S, Sievert H, Sabatino J, et al. Percutaneous closure versus medical treatment in stroke patients with patent foramen ovale: a systematic review and meta-analysis. *Ann Intern Med.* 2018;168:343–350.
- Ng PY, Ng AK, Subramaniam B, et al. Association of preoperatively diagnosed patent foramen ovale with perioperative ischemic stroke. *JAMA*. 2018;319:452–462.