UC Irvine UC Irvine Previously Published Works

Title

Enlarged perivascular spaces and plasma Aβ42/Aβ40 ratio in older adults without dementia

Permalink

https://escholarship.org/uc/item/4g2887bc

Authors

Kapoor, Arunima Gaubert, Aimée Yew, Belinda <u>et al.</u>

Publication Date

2023-08-01

DOI

10.1016/j.neurobiolaging.2023.04.004

Peer reviewed



HHS Public Access

Author manuscript *Neurobiol Aging.* Author manuscript; available in PMC 2024 February 08.

Published in final edited form as:

Neurobiol Aging. 2023 August ; 128: 43-48. doi:10.1016/j.neurobiolaging.2023.04.004.

Enlarged perivascular spaces and plasma A β 42/A β 40 ratio in older adults without dementia

Arunima Kapoor, MSc¹, Aimee Gaubert, BA², Belinda Yew, PhD³, Jung Yun Jang, PhD², Shubir Dutt, MA³, Yanrong Li, BA², John Paul M. Alitin, BA², Amy Nguyen, BS², Jean K Ho, PhD², Anna E. Blanken, PhD⁴, Isabel J Sible, MA³, Anisa Marshall, MS³, Fatemah Shenasa¹, Kathleen Rodgers, PhD⁵, Alessandra C. Martini, PhD⁶, Elizabeth Head, PhD⁶, Daniel A Nation, PhD^{1,2}

¹Department of Psychological Science, University of California, Irvine, Irvine, CA, USA

²Institute for Memory Impairments and Neurological Disorders, University of California, Irvine, Irvine, CA, USA

³Department of Psychology, University of Southern California, Los Angeles, CA, USA

⁴San Francisco Veterans Affairs Health Care System & Department of Psychiatry, University of California, San Francisco, San Francisco, CA

⁵Center for Innovations in Brain Science, Department of Pharmacology, University of Arizona, Tucson, AZ, USA

⁶Department of Pathology and Laboratory Medicine, University of California, Irvine, Irvine, CA, USA

Abstract

Dilation of perivascular spaces (PVS) in the brain may indicate poor fluid drainage due to accumulation of perivascular cell debris, waste, and proteins, including amyloid-beta (A β). No prior study has assessed whether plasma A β levels are related to PVS in older adults without dementia. Independently living older adults (N = 56, mean age = 68.2 years; SD = 6.5; 30.4% male) free of dementia or clinical stroke were recruited from the community and underwent brain MRI, and venipuncture. PVS were qualitatively scored and dichotomized to low PVS burden (scores 0–1,) or high PVS burden (score >1). Plasma was assayed using a Quanterix Simoa[®]> Kit to quantify A β 42 and A β 40 levels. A significant difference was observed in plasma A β 42/A β 40 ratio between low and high PVS burden, controlling for age (F(1,53) = 5.59 p = 0.022, η 2 = .10), with lower A β 42/A β 40 ratio in the high PVS burden group. Dilation of PVS is associated with lower plasma A β 42/A β 40 ratio, which may indicate higher cortical amyloid deposition. Future longitudinal studies examining PVS changes, and the pathogenesis of AD are warranted.

Conflict of Interest/Disclosures: None

Correspondence: Daniel A. Nation, Ph.D., Department of Psychological Science, Institute for Memory Impairments and Neurological Disorders, University of California Irvine, 4564 Social and Behavioral Sciences Gateway, Irvine, CA 92697-7085, (949) 824-9339, dnation@uci.edu. Author Contributions

Daniel A Nation: Conceptualization, Methodology, Formal Analysis, Writing - Review & Editing, Supervision; **Arunima Kapoor**: Formal Analysis, Investigation, Data Curation, Writing - Original Draft. **All Co-Authors**: Investigation, Data Curation, Writing - Review & Editing.

Keywords

Aβ42/Aβ40 Ratio; Alzheimer's Disease; Perivascular Spaces; Small Vessel Disease; Vascular Cognitive Impairment

Perivascular spaces (PVS) are part of the brain's glymphatic system, which enables movement and distribution of substances, and clearance of metabolic waste and proteins (Bakker et al., 2016; Plog and Nedergaard, 2018; Wardlaw et al., 2020). Dilation of this PVS is a feature of small vessel disease and represents underlying damage to the cerebral vasculature (Doubal et al., 2010). Enlarged PVS are associated with aging, cognitive impairment, Alzheimer's disease (AD), depression and multiple sclerosis, among other conditions (Francis et al., 2019; Wardlaw et al., 2020). While the precise mechanism of waste clearance in the brain is still under investigation, dilation of PVS may indicate poor cerebral fluid drainage due to accumulation of perivascular cell debris and proteins, including amyloid-beta (A β) and other toxic waste products (Bakker et al., 2016; Keable et al., 2016; Roher et al., 2003).

Aβ deposition is currently considered a hallmark and key pathophysiological marker of AD (Jack et al., 2018). The amyloid cascade hypothesis posits that aggregation of A β in the brain impairs synaptic function, damaging neurons and leading to neurodegeneration, cognitive impairment and ultimately dementia (Hardy and Selkoe, 2002; Hardy and Higgins, 1992). The causal role of A β deposition has since been called into question by evidence from failed clinical trials indicating clearance of A β does not lead to robust or reproducible cognitive benefits (Knopman et al., 2021). Nevertheless, Aß biomarkers remain important hallmarks of AD pathophysiology regardless of their status as a treatment target. Currently, A β can be measured in the brain parenchyma using amyloid positron emission tomography (PET), as well as in cerebrospinal fluid (CSF) and blood using biochemical assays (Blennow et al., 2015a; Hansson et al., 2019a; Herholz and Ebmeier, 2011). Amyloid PET and CSF sample collection are both relatively invasive procedures, requiring injection of a radiotracer and lumbar puncture, respectively (Blennow et al., 2015b). However, novel specific and sensitive assays now allow AB to be measured in plasma (Blennow, 2017). Low plasma A\beta42/A\beta40 ratio is associated with higher cortical amyloid deposition (Fandos et al., 2017a) and risk of developing AD, making it a valuable biomarker (Doecke et al., 2020a; Graff-Radford et al., 2007; van Oijen et al., 2006a).

Few prior studies have examined whether plasma $A\beta$ levels may be associated with enlarged PVS. Enlarged PVS have been linked to vascular $A\beta$ deposition in cerebral amyloid angiopathy (CAA) based on neuropathological examination of the brain (Perosa et al., 2022a). Similarly, in patients with Alzheimer's disease–related cognitive impairment, enlarged PVS in the centrum semiovale are associated with $A\beta$ positivity using amyloid PET imaging (Kim et al., 2021). One previous study has also observed a relationship between CSF biomarkers of AD and enlargement of PVS in a sample of amyloid positive cognitively normal individuals on the AD continuum (Vilor-Tejedor et al., 2021a). Yet, to the best of our knowledge, no prior study has assessed whether lower plasma $A\beta$ levels are related to enlarged PVS in healthy older adults.

The current study examined whether plasma A β levels differ between older adults with higher number of enlarged PVS visible on MRI compared to those with no or minimal enlarged PVS burden. We hypothesized that plasma A β levels will be lower in individuals with higher burden of enlarged PVS.

Methods

Participants

Participants were recruited from the community and all study procedures were conducted at the Vascular Senescence and Cognition (VaSC) Study at the University of Southern California (USC) and University of California, Irvine (UCI). Older adults aged 55 years or older who were living independently were included. Exclusion criteria included history of clinical stroke, dementia, myocardial infarction, major neurological or psychiatric disorder impacting cognition, MRI contraindication, current organ failure, and other systemic or neurological illness that may impact central nervous system function. History of vascular risk factors, including hypertension, body mass index, dyslipidemia, diabetes, as well as history of other medical illnesses, was determined by clinical interview. This study was approved by the University of Southern California and University of California, Irvine Institutional Review Board. All participants gave informed consent and underwent detailed clinical assessment to determine demographics and medical history, blood draw for quantification of A β levels and brain MRI for quantification of PVS. All participants also underwent comprehensive neuropsychological assessment evaluating multiple cognitive domains. Results of cognitive testing were reviewed by two, blinded neuropsychologists (JJ, DN) and all participants were determined to be free of dementia by clinical consensus conference.

Neuroimaging

All participants at both study sites underwent a brain MRI on a Siemens 3T Prisma scanner using identical protocols. The following sequences were examined for the current analysis: 3D T1-weighted anatomical scan for qualitative assessment of brain structures and abnormalities (Scan parameters: TR = 2300 ms; TE = 2.98 ms; TI = 900 ms; flip angle = 9 deg; resolution = $1.0 \times 1.0 \times 1.2$ mm³), T2-weighted scan for identification of enlarged PVS (Scan parameters: TR = 10000 ms; TE = 88.0 ms; flip angle = 120 deg; resolution = $0.8 \times 0.8 \times 3.5$ mm³) and FLAIR (Scan parameters: TR = 10000 ms; TE = 91.0 ms; flip angle = 150 deg; resolution = $0.9 \times 0.9 \times 5.0$ mm³) for differentiation of PVS in the context of white matter hyperintensities.

Perivascular Spaces—PVS were identified in accordance with established neuroimaging standards for SVD (Smith et al., 2019) and scored using the *Enlarged Perivascular Spaces (EPVS): A Visual Rating Scale and User Guide* developed by Potter, Morris & Wardlaw (2015). (Potter et al., 2015). PVS were scored by a blinded doctoral candidate (AK) who was trained by a board-certified neuroradiologist and has 6 years of experience scoring small vessel disease. The basal ganglia, centrum semiovale, and midbrain were examined. For the basal ganglia and centrum semiovale, at least 3 slices were reviewed in the locations as described in the scoring guide. The slice with the highest PVS count was recorded. Both

Kapoor et al.

hemispheres of the brain were reviewed but only the highest number from one side was scored. All images were scored on the axial orientation. Overall PVS score was the score of anatomical region with the highest score. Scores ranged from 0 (no enlarged PVS) to 4 (>40 enlarged PVS, severe) and were dichotomized to low enlarged PVS burden (scores of 0-1, none or mild) or high enlarged PVS burden (score >1, moderate-severe). White matter hyperintensities were qualitatively scored using the Fazekas scale on the FLAIR sequence.

Venipuncture

Venipuncture was performed after an overnight 12-hour fast. Blood was drawn into 6 mL K₃EDTA-coated tubes. Plasma was separated by density gradient centrifugation at $1000 \times \text{g}$ for 10 minutes at room temperature. Plasma was aliquoted into cryovials and stored at -80 °C until the assay was conducted.

Aβ Quantification

Plasma levels of A β 40 and A β 42 were determined and A β 42/A β 40 ratio was calculated. A β 40 and A β 42 were processed using the digital immunoassay, Simoa^{®>} Neurology 3-Plex A (N3PA) Advantage Kit (Quanterix), following the manufacturer's protocol. Accepted ranges were as follows: A $\beta_{1-40} = 0 - 560$ pg/mL and A $\beta_{1-42} = 0 - 240$ pg/mL.

Statistical Analyses

All analyses were performed using IBM SPSS Statistics 27, R Version 3.6.1 and GraphPad Prism version 8.0.0. Demographic variables were computed to characterize the sample. One-way ANCOVA was conducted to compare A β 40, A β 42, A β 42/A β 40 ratio between low and high enlarged PVS burden controlling for age. Significance threshold was set at p < .05. No prior studies were available to conduct a sample size calculation, however, based on a sensitivity power analysis, our sample size with 80% power and α = .05 was sufficient to detect a medium-large effect size.

Results

A total of 56 participants were included in the current analysis. Age of study participants ranged from 55 to 84 years (Median = 68, Interquartile Range (IQR) = 12) and years of education ranged from 9 to 20 (Median = 16, IQR = 2). Participant characteristics are reported in Table I. Thirty-nine (69.6%) had high overall burden (Figure I), 37 (66.1%) participants had high burden of enlarged PVS in the centrum semiovale, and 17 (30.4%) had high burden in the basal ganglia. Majority (N = 52, 92.9%) had enlarged PVS in the midbrain. No differences in demographic factors were observed between those with high versus low burden of enlarged PVS (Table 1). Based on detailed neuropsychological assessment, none of the participants met criteria for dementia and 9met criteria for mild cognitive impairment, which did not differ by PVS burden (p = .562).

Aβ Levels in Low and High Enlarged PVS Burden

There was a significant difference in plasma $A\beta 42/A\beta 40$ ratio between low and high overall PVS burden (Figure I), controlling for age (F(1,53) = 5.59 p = 0.022, η^2 = .10), with lower A $\beta 42/A\beta 40$ ratio in high PVS burden group (estimated marginal mean = .050) compared to

the low PVS burden group (estimated marginal mean = .062). This difference was driven primarily by enlarged PVS in the centrum semiovale (F(1,53) = 6.07 p = 0.017, η^2 = .10). No difference in plasma A β 42/A β 40 ratio was observed between low versus high PVS burden in the basal ganglia (F(1,53) = 0.02, p = 0.898).

No difference was observed in A β 42 or A β 40 levels between groups, although the difference in A β 42 levels between low and high overall burden of PVS was approaching significance (F(1,53) = 3.65 p = 0.064, η^2 = .06, Figure I).

A correlation analysis between PVS score and A β 42/40 ratio yielded similar results: PVS score in the centrum semiovale was associated with A β 42/40 ratio (r = -.281, p = .036, N = 56) while PVS score in the basal ganglia was not associated with A β 42/40 ratio (r = -.076, p = .577, N = 56)

We conducted additional analyses including MCI diagnosis in our model, which yielded the same results. There was significantly lower plasma A β 42/A β 40 ratio in older adults with higher overall PVS burden relative to those with lower PVS burden, controlling for age and diagnosis (F(1, 52) = 5.03 p = 0.029, η 2 = .09). Similarly, this lower plasma A β 42/A β 40 ratio was primarily observed in those with enlarged PVS specifically in the centrum semiovale (F(1, 52) = 5.20 p = 0.027, η 2 = .09). No difference in plasma A β 42/A β 40 ratio was observed between low versus high PVS burden in the basal ganglia after adjusting for age and diagnosis (F(1, 52) = 0.00, p = 0.997).

Discussion

A β deposition is a key feature of AD and recent advances in blood-based fluid biomarkers have allowed detection of A β 40 and A β 42 levels in plasma (Doecke et al., 2020b; Jack et al., 2018; van Oijen et al., 2006b). Prior studies have hypothesized that elimination of A β from the brain occurs via perivascular spaces and that failure to eliminate A β may contribute to the pathogenesis of AD (Preston et al., 2003a; Roher et al., 2003b). To the best of our knowledge, this is the first study to demonstrate that lower plasma A β 42/A β 40 ratio is associated with greater dilation of PVS in the brain.

CSF concentration of A β 42 is a crucial biomarker for AD diagnosis, however the ratio of A β 42 to A β 40 is more valuable in diagnosing AD (Hansson et al., 2019b). Similarly, lower plasma A β 42/A β 40 ratio is indicative of greater A β deposition and is able to predict amyloid-PET positivity and risk of AD (Doecke et al., 2020b; Pérez-Grijalba et al., 2018). Accumulation of A β in the cortex or cerebral vessels could impair drainage of interstitial fluid leading to enlarged PVS (Preston et al., 2003b). Higher burden of enlarged PVS in the centrum semiovale has previously been reported in amyloid-PET positive individuals with AD-related cognitive impairment (Kim et al., 2021), however findings have been inconsistent (Banerjee et al., 2017; Wang et al., 2021). One post-mortem study, however, found that greater cerebrovascular amyloid deposition was associated with enlarged perivascular spaces (Perosa et al., 2022b).

Our findings are consistent with these prior studies, demonstrating that lower levels of amyloid circulating in blood—and therefore greater deposition of amyloid in the brain

Kapoor et al.

(Fandos et al., 2017b)—is associated with dilation of the PVS. Our findings are also consistent with the literature showing enlargement of PVS in the centrum semiovale specifically may be associated with A β pathologies (Charidimou et al., 2015), while enlargement in the basal ganglia may instead be more indicative of arteriolosclerosis and hypertensive arteriopathy (Vilor-Tejedor et al., 2021b). Given the role of PVS in the centrum semiovale in CAA as defined by the Boston criteria version 2.0 (Charidimou et al., 2022), our observation of a greater association of A β 42/40 with PVS in the centrum semiovale could indicate presence of CAA. However, additional studies—particularly those employing

These findings also lend support to the use of plasma $A\beta 42/A\beta 40$ ratio as valuable marker of not only AD-related changes in the brain but also changes in the cerebral microvasculature (Gurol et al., 2006). Prior studies have observed an association between amyloid in plasma specifically and other cerebrovascular pathology, such as white matter hyperintensities (Janelidze et al., 2016a). Plasma amyloid is known to affect endothelial cell function, and vascular changes such as chronic cerebral hypoperfusion may stimulate production of A β , specifically in circulation (Bennett et al., 2000; Janelidze et al., 2016b; Paris et al., 2003). Therefore, it remains unclear whether plasma levels of A β may be more closely related to cerebrovascular pathology compared to other methods of assessing A β , such as using PET or CSF.

longitudinal designs— are needed to further determine the association of PVS in the basal

ganglia and centrum semiovale to arteriolosclerosis and AB pathologies.

One limitation of this study is the cross-sectional study design and does not provide insight into causality or directionality. It is possible that PVS dilation is secondary to $A\beta$ deposition, or that $A\beta$ deposition occurs due to other processes that are also associated with PVS dilation. Longitudinal studies are warranted to determine causality and directionality as well as examine any moderating or mediating factors that could influence this relation. Future studies could elucidate whether A β deposition may be a cause or consequence of PVS dilation. However, given that our sample includes older adults free of stroke and dementia, our findings suggest that plasma $A\beta 42/A\beta 40$ ratio could be altered prior to the development of cognitive impairment and could serve as pre-clinical marker. Moreover, plasma levels of A β 42 and A β 40 can be obtained non-invasively, while current methods of determining amyloid levels require invasive procedure (Hansson et al., 2019b). Another limitation of this study is that amyloid is also produced and metabolized peripherally and therefore concentrations may be impacted by cerebral and peripheral factors (Janelidze et al., 2016b; Roher et al., 2009). Despite this, we observed an association between plasma levels of $A\beta$ and microvascular changes visible on brain MRI, which suggests that plasma levels of $A\beta$ may be related to cerebrovascular changes. While this study utilized qualitative visual rating of PVS, future studies could use PVS volumetry, which may allow greater granularity and variability. Pipelines to quantify PVS volumes are currently being developed (Ballerini et al., 2020; Sepehrband et al., 2019; Spijkerman et al., 2022) and this study can be further validated using such methods. Moreover, while our sample in this study consisted primarily of healthy older adults, future studies should also examine this association in individuals with CAA and Alzheimer's disease. In addition, APOE4 status may play a role in this association and additional studies could explore the mediating or moderating role of APOE4 status on the association between AB and PVS.

Vascular dysfunction is strongly linked to the development of AD and it is hypothesized that vascular factors may play a key role in the pathogenesis of the disease (Sweeney et al., 2019). Our findings further support a link between breakdown of the cerebral vasculature and development of AD pathophysiological changes. Future studies are warranted to directly evaluate how PVS and the glymphatic system may be involved in the development of AD.

Acknowledgements:

This research was supported by National Institutes of Health grants (DAN: R01AG064228, R01AG060049, P50AG016573, P01AG052350), the Alzheimer's Association (DAN: AARG-17-532905), and the Canadian Institutes of Health Research (AK: DFD-170763).

References

- Bakker ENTP, Bacskai BJ, Arbel-Ornath M, Aldea R, Bedussi B, Morris AWJ, Weller RO, Carare RO, 2016. Lymphatic Clearance of the Brain: Perivascular, Paravascular and Significance for Neurodegenerative Diseases. Cell Mol Neurobiol 36, 181–194. 10.1007/s10571-015-0273-8 [PubMed: 26993512]
- Ballerini L, Booth T, Valdés Hernández M. del C., Wiseman S, Lovreglio R, Muñoz Maniega S, Morris Z, Pattie A, Corley J, Gow A, Bastin ME, Deary IJ, Wardlaw J, 2020. Computational quantification of brain perivascular space morphologies: Associations with vascular risk factors and white matter hyperintensities. A study in the Lothian Birth Cohort 1936. Neuroimage Clin 25, 102120. 10.1016/ j.nicl.2019.102120 [PubMed: 31887717]
- Banerjee G, Kim HJ, Fox Z, Jäger HR, Wilson D, Charidimou A, Na HK, Na DL, Seo SW, Werring DJ, 2017. MRI-visible perivascular space location is associated with Alzheimer's disease independently of amyloid burden. Brain 140, 1107–1116. 10.1093/brain/awx003 [PubMed: 28335021]
- Bennett SAL, Pappas BA, Stevens WD, Davidson CM, Fortin T, Chen J, 2000. Cleavage of amyloid precursor protein elicited by chronic cerebral hypoperfusion. Neurobiol Aging 21, 207–214. 10.1016/S0197-4580(00)00131-7 [PubMed: 10867205]
- Blennow K, 2017. A Review of Fluid Biomarkers for Alzheimer's Disease: Moving from CSF to Blood. Neurol Ther 6, 15–24. 10.1007/s40120-017-0073-9 [PubMed: 28733960]
- Blennow K, Mattsson N, Schöll M, Hansson O, Zetterberg H, 2015a. Amyloid biomarkers in Alzheimer's disease. Trends Pharmacol Sci 36, 297–309. 10.1016/j.tips.2015.03.002 [PubMed: 25840462]
- Blennow K, Mattsson N, Schöll M, Hansson O, Zetterberg H, 2015b. Amyloid biomarkers in Alzheimer's disease. Trends Pharmacol Sci 36, 297–309. 10.1016/j.tips.2015.03.002 [PubMed: 25840462]
- Charidimou A, Boulouis G, Frosch MP, Baron J-C, Pasi M, Albucher JF, Banerjee G, Barbato C, Bonneville F, Brandner S, Calviere L, Caparros F, Casolla B, Cordonnier C, Delisle M-B, Deramecourt V, Dichgans M, Gokcal E, Herms J, Hernandez-Guillamon M, Jäger HR, Jaunmuktane Z, Linn J, Martinez-Ramirez S, Martínez-Sáez E, Mawrin C, Montaner J, Moulin S, Olivot J-M, Piazza F, Puy L, Raposo N, Rodrigues MA, Roeber S, Romero JR, Samarasekera N, Schneider JA, Schreiber S, Schreiber F, Schwall C, Smith C, Szalardy L, Varlet P, Viguier A, Wardlaw JM, Warren A, Wollenweber FA, Zedde M, van Buchem MA, Gurol ME, Viswanathan A, Al-Shahi Salman R, Smith EE, Werring DJ, Greenberg SM, 2022. The Boston criteria version 2.0 for cerebral amyloid angiopathy: a multicentre, retrospective, MRI–neuropathology diagnostic accuracy study. Lancet Neurol 21, 714–725. 10.1016/S1474-4422(22)00208-3 [PubMed: 35841910]
- Charidimou A, Hong YT, Jäger HR, Fox Z, Aigbirhio FI, Fryer TD, Menon DK, Warburton EA, Werring DJ, Baron J-C, 2015. White Matter Perivascular Spaces on Magnetic Resonance Imaging. Stroke 46, 1707–1709. 10.1161/STROKEAHA.115.009090 [PubMed: 25908461]
- Doecke JD, Pérez-Grijalba V, Fandos N, Fowler C, Villemagne VL, Masters CL, Pesini P, Sarasa M, 2020a. Total Aβ 42 /Aβ 40 ratio in plasma predicts amyloid-PET status, independent of

Kapoor et al.

- Doecke JD, Pérez-Grijalba V, Fandos N, Fowler C, Villemagne VL, Masters CL, Pesini P, Sarasa M, 2020b. Total Aβ 42 /Aβ 40 ratio in plasma predicts amyloid-PET status, independent of clinical AD diagnosis. Neurology 94, e1580–e1591. 10.1212/WNL.00000000009240 [PubMed: 32179698]
- Doubal FN, MacLullich AMJ, Ferguson KJ, Dennis MS, Wardlaw JM, 2010. Enlarged Perivascular Spaces on MRI Are a Feature of Cerebral Small Vessel Disease. Stroke 41, 450–454. 10.1161/ STROKEAHA.109.564914 [PubMed: 20056930]
- Fandos N, Pérez-Grijalba V, Pesini P, Olmos S, Bossa M, Villemagne VL, Doecke J, Fowler C, Masters CL, Sarasa M, 2017a. Plasma amyloid β 42/40 ratios as biomarkers for amyloid β cerebral deposition in cognitively normal individuals. Alzheimer's & Dementia: Diagnosis, Assessment & Disease Monitoring 8, 179–187. 10.1016/j.dadm.2017.07.004
- Fandos N, Pérez-Grijalba V, Pesini P, Olmos S, Bossa M, Villemagne VL, Doecke J, Fowler C, Masters CL, Sarasa M, 2017b. Plasma amyloid β 42/40 ratios as biomarkers for amyloid β cerebral deposition in cognitively normal individuals. Alzheimer's & Dementia: Diagnosis, Assessment & Disease Monitoring 8, 179–187. 10.1016/j.dadm.2017.07.004
- Francis F, Ballerini L, Wardlaw JM, 2019. Perivascular spaces and their associations with risk factors, clinical disorders and neuroimaging features: A systematic review and meta-analysis. International Journal of Stroke 14, 359–371. 10.1177/1747493019830321 [PubMed: 30762496]
- Graff-Radford NR, Crook JE, Lucas J, Boeve BF, Knopman DS, Ivnik RJ, Smith GE, Younkin LH, Petersen RC, Younkin SG, 2007. Association of Low Plasma Aβ42/Aβ40 Ratios With Increased Imminent Risk for Mild Cognitive Impairment and Alzheimer Disease. Arch Neurol 64, 354. 10.1001/archneur.64.3.354 [PubMed: 17353377]
- Gurol ME, Irizarry MC, Smith EE, Raju S, Diaz-Arrastia R, Bottiglieri T, Rosand J, Growdon JH, Greenberg SM, 2006. Plasma -amyloid and white matter lesions in AD, MCI, and cerebral amyloid angiopathy. Neurology 66, 23–29. 10.1212/01.wnl.0000191403.95453.6a [PubMed: 16401840]
- Hansson O, Lehmann S, Otto M, Zetterberg H, Lewczuk P, 2019a. Advantages and disadvantages of the use of the CSF Amyloid β (A β) 42/40 ratio in the diagnosis of Alzheimer's Disease. Alzheimers Res Ther 11, 34. 10.1186/s13195-019-0485-0 [PubMed: 31010420]
- Hansson O, Lehmann S, Otto M, Zetterberg H, Lewczuk P, 2019b. Advantages and disadvantages of the use of the CSF Amyloid β (A β) 42/40 ratio in the diagnosis of Alzheimer's Disease. Alzheimers Res Ther 11, 34. 10.1186/s13195-019-0485-0 [PubMed: 31010420]
- Hardy J, Selkoe DJ, 2002. The amyloid hypothesis of Alzheimer's disease: progress and problems on the road to therapeutics. Science 297, 353–6. 10.1126/science.1072994 [PubMed: 12130773]
- Hardy JA, Higgins GA, 1992. Alzheimer's Disease: The Amyloid Cascade Hypothesis. Science (1979) 256, 184–185. 10.1126/science.1566067
- Herholz K, Ebmeier K, 2011. Clinical amyloid imaging in Alzheimer's disease. Lancet Neurol 10, 667–670. 10.1016/S1474-4422(11)70123-5 [PubMed: 21683932]
- Jack CR, Bennett DA, Blennow K, Carrillo MC, Dunn B, Haeberlein SB, Holtzman DM, Jagust W, Jessen F, Karlawish J, Liu E, Molinuevo JL, Montine T, Phelps C, Rankin KP, Rowe CC, Scheltens P, Siemers E, Snyder HM, Sperling R, Contributors, 2018. NIA-AA Research Framework: Toward a biological definition of Alzheimer's disease. Alzheimers Dement 14, 535– 562. 10.1016/j.jalz.2018.02.018 [PubMed: 29653606]
- Janelidze S, Stomrud E, Palmqvist S, Zetterberg H, van Westen D, Jeromin A, Song L, Hanlon D, Tan Hehir CA, Baker D, Blennow K, Hansson O, 2016a. Plasma β-amyloid in Alzheimer's disease and vascular disease. Sci Rep 6, 26801. 10.1038/srep26801 [PubMed: 27241045]
- Janelidze S, Stomrud E, Palmqvist S, Zetterberg H, van Westen D, Jeromin A, Song L, Hanlon D, Tan Hehir CA, Baker D, Blennow K, Hansson O, 2016b. Plasma β-amyloid in Alzheimer's disease and vascular disease. Sci Rep 6, 26801. 10.1038/srep26801 [PubMed: 27241045]
- Keable A, Fenna K, Yuen HM, Johnston DA, Smyth NR, Smith C, Salman RA-S, Samarasekera N, Nicoll JAR, Attems J, Kalaria RN, Weller RO, Carare RO, 2016. Deposition of amyloid β in the walls of human leptomeningeal arteries in relation to perivascular drainage pathways in cerebral

amyloid angiopathy. Biochimica et Biophysica Acta (BBA) - Molecular Basis of Disease 1862, 1037–1046. 10.1016/j.bbadis.2015.08.024 [PubMed: 26327684]

- Kim HJ, Cho H, Park M, Kim JW, Ahn SJ, Lyoo CH, Suh SH, Ryu YH, 2021. MRI-Visible Perivascular Spaces in the Centrum Semiovale Are Associated with Brain Amyloid Deposition in Patients with Alzheimer Disease–Related Cognitive Impairment. American Journal of Neuroradiology 42, 1231–1238. 10.3174/ajnr.A7155 [PubMed: 33985952]
- Knopman DS, Jones DT, Greicius MD, 2021. Failure to demonstrate efficacy of aducanumab: An analysis of the EMERGE and ENGAGE trials as reported by Biogen, December 2019. Alzheimer's & Dementia 17, 696–701. 10.1002/alz.12213

Paris D, Humphrey J, Quadros A, Patel N, Crescentini R, Crawford F, Mullan M, 2003. Vasoactive effects of A beta in isolated human cerebrovessels and in a transgenic mouse model of Alzheimer's disease: role of inflammation. Neurol Res 25, 642–651. [PubMed: 14503019]

- Pérez-Grijalba V, Romero J, Pesini P, Sarasa L, Monleón I, San-José I, Arbizu J, Martínez-Lage P, Munuera J, Ruiz A, Tárraga L, Boada M, Sarasa M, 2018. Plasma Aβ42/40 Ratio Detects Early Stages of Alzheimer's Disease and Correlates with CSF and Neuroimaging Biomarkers in the AB255 Study. J Prev Alzheimers Dis 1–8. 10.14283/jpad.2018.41
- Perosa V, Oltmer J, Munting LP, Freeze WM, Auger CA, Scherlek AA, van der Kouwe AJ, Iglesias JE, Atzeni A, Bacskai BJ, Viswanathan A, Frosch MP, Greenberg SM, van Veluw SJ, 2022a. Perivascular space dilation is associated with vascular amyloid-β accumulation in the overlying cortex. Acta Neuropathol 143, 331–348. 10.1007/s00401-021-02393-1 [PubMed: 34928427]
- Perosa V, Oltmer J, Munting LP, Freeze WM, Auger CA, Scherlek AA, van der Kouwe AJ, Iglesias JE, Atzeni A, Bacskai BJ, Viswanathan A, Frosch MP, Greenberg SM, van Veluw SJ, 2022b. Perivascular space dilation is associated with vascular amyloid-β accumulation in the overlying cortex. Acta Neuropathol 143, 331–348. 10.1007/s00401-021-02393-1 [PubMed: 34928427]
- Plog BA, Nedergaard M, 2018. The Glymphatic System in Central Nervous System Health and Disease: Past, Present, and Future. Annual Review of Pathology: Mechanisms of Disease 13, 379–394. 10.1146/annurev-pathol-051217-111018
- Potter GM, Chappell FM, Morris Z, Wardlaw JM, 2015. Cerebral Perivascular Spaces Visible on Magnetic Resonance Imaging: Development of a Qualitative Rating Scale and its Observer Reliability. Cerebrovascular Diseases 39, 224–231. 10.1159/000375153 [PubMed: 25823458]
- Preston SD, Steart P. v., Wilkinson A, Nicoll JAR, Weller RO, 2003a. Capillary and arterial cerebral amyloid angiopathy in Alzheimer's disease: defining the perivascular route for the elimination of amyloid β from the human brain. Neuropathol Appl Neurobiol 29, 106–117. 10.1046/j.1365-2990.2003.00424.x [PubMed: 12662319]
- Preston SD, Steart P. v., Wilkinson A, Nicoll JAR, Weller RO, 2003b. Capillary and arterial cerebral amyloid angiopathy in Alzheimer's disease: defining the perivascular route for the elimination of amyloid β from the human brain. Neuropathol Appl Neurobiol 29, 106–117. 10.1046/j.1365-2990.2003.00424.x [PubMed: 12662319]
- Roher AE, Esh CL, Kokjohn TA, Castaño EM, van Vickle GD, Kalback WM, Patton RL, Luehrs DC, Daugs ID, Kuo Y, Emmerling MR, Soares H, Quinn JF, Kaye J, Connor DJ, Silverberg NB, Adler CH, Seward JD, Beach TG, Sabbagh MN, 2009. Amyloid beta peptides in human plasma and tissues and their significance for Alzheimer's disease. Alzheimer's & Dementia 5, 18–29. 10.1016/j.jalz.2008.10.004
- Roher AE, Kuo Y-M, Esh C, Knebel C, Weiss N, Kalback W, Luehrs DC, Childress JL, Beach TG, Weller RO, Kokjohn TA, 2003a. Cortical and leptomeningeal cerebrovascular amyloid and white matter pathology in Alzheimer's disease. Mol Med 9, 112–22. [PubMed: 12865947]
- Roher AE, Kuo Y-M, Esh C, Knebel C, Weiss N, Kalback W, Luehrs DC, Childress JL, Beach TG, Weller RO, Kokjohn TA, 2003b. Cortical and leptomeningeal cerebrovascular amyloid and white matter pathology in Alzheimer's disease. Mol Med 9, 112–22. [PubMed: 12865947]
- Sepehrband F, Barisano G, Sheikh-Bahaei N, Cabeen RP, Choupan J, Law M, Toga AW, 2019. Image processing approaches to enhance perivascular space visibility and quantification using MRI. Sci Rep 9, 12351. 10.1038/s41598-019-48910-x [PubMed: 31451792]
- Smith EE, Biessels GJ, de Guio F, de Leeuw FE, Duchesne S, Düring M, Frayne R, Ikram MA, Jouvent E, MacIntosh BJ, Thrippleton MJ, Vernooij MW, Adams H, Backes WH, Ballerini L, Black SE, Chen C, Corriveau R, DeCarli C, Greenberg SM, Gurol ME, Ingrisch M, Job D, Lam

BYK, Launer LJ, Linn J, McCreary CR, Mok VCT, Pantoni L, Pike GB, Ramirez J, Reijmer YD, Romero JR, Ropele S, Rost NS, Sachdev PS, Scott CJM, Seshadri S, Sharma M, Sourbron S, Steketee RME, Swartz RH, van Oostenbrugge R, van Osch M, van Rooden S, Viswanathan A, Werring D, Dichgans M, Wardlaw JM, 2019. Harmonizing brain magnetic resonance imaging methods for vascular contributions to neurodegeneration. Alzheimers Dement (Amst) 11, 191–204. 10.1016/j.dadm.2019.01.002 [PubMed: 30859119]

Spijkerman JM, Zwanenburg JJM, Bouvy WH, Geerlings MI, Biessels GJ, Hendrikse J, Luijten PR, Kuijf HJ, 2022. Automatic quantification of perivascular spaces in T2-weighted images at 7 T MRI. Cereb Circ Cogn Behav 3, 100142. 10.1016/j.cccb.2022.100142 [PubMed: 36324395]

- Sweeney MD, Montagne A, Sagare AP, Nation DA, Schneider LS, Chui HC, Harrington MG, Pa J, Law M, Wang DJJ, Jacobs RE, Doubal FN, Ramirez J, Black SE, Nedergaard M, Benveniste H, Dichgans M, Iadecola C, Love S, Bath PM, Markus HS, Salman RA, Allan SM, Quinn TJ, Kalaria RN, Werring DJ, Carare RO, Touyz RM, Williams SCR, Moskowitz MA, Katusic ZS, Lutz SE, Lazarov O, Minshall RD, Rehman J, Davis TP, Wellington CL, González HM, Yuan C, Lockhart SN, Hughes TM, Chen CLH, Sachdev P, O'Brien JT, Skoog I, Pantoni L, Gustafson DR, Biessels GJ, Wallin A, Smith EE, Mok V, Wong A, Passmore P, Barkof F, Muller M, Breteler MMB, Román GC, Hamel E, Seshadri S, Gottesman RF, van Buchem MA, Arvanitakis Z, Schneider JA, Drewes LR, Hachinski V, Finch CE, Toga AW, Wardlaw JM, Zlokovic B. v, 2019. Vascular dysfunction-The disregarded partner of Alzheimer's disease. Alzheimers Dement 15, 158–167. 10.1016/j.jalz.2018.07.222 [PubMed: 30642436]
- van Oijen M, Hofman A, Soares HD, Koudstaal PJ, Breteler MM, 2006a. Plasma Aβ1–40 and Aβ1–42 and the risk of dementia: a prospective case-cohort study. Lancet Neurol 5, 655–660. 10.1016/ S1474-4422(06)70501-4 [PubMed: 16857570]
- van Oijen M, Hofman A, Soares HD, Koudstaal PJ, Breteler MM, 2006b. Plasma Aβ1–40 and Aβ1–42 and the risk of dementia: a prospective case-cohort study. Lancet Neurol 5, 655–660. 10.1016/ S1474-4422(06)70501-4 [PubMed: 16857570]
- Vilor-Tejedor N, Ciampa I, Operto G, Falcón C, Suárez-Calvet M, Crous-Bou M, Shekari M, Arenaza-Urquijo EM, Milà-Alomà M, Grau-Rivera O, Minguillon C, Kollmorgen G, Zetterberg H, Blennow K, Guigo R, Molinuevo JL, Gispert JD, Beteta A, Brugulat A, Cacciaglia R, Cañas A, Deulofeu C, Cumplido I, Dominguez R, Emilio M, Fauria K, Fuentes S, Hernandez L, Huesa G, Huguet J, Marne P, Menchón T, Polo A, Pradas S, Rodriguez-Fernandez B, Sala-Vila A, Sánchez-Benavides G, Salvadó G, Soteras A, Vilanova M, 2021a. Perivascular spaces are associated with tau pathophysiology and synaptic dysfunction in early Alzheimer's continuum. Alzheimers Res Ther 13, 135. 10.1186/s13195-021-00878-5 [PubMed: 34353353]
- Vilor-Tejedor N, Ciampa I, Operto G, Falcón C, Suárez-Calvet M, Crous-Bou M, Shekari M, Arenaza-Urquijo EM, Milà-Alomà M, Grau-Rivera O, Minguillon C, Kollmorgen G, Zetterberg H, Blennow K, Guigo R, Molinuevo JL, Gispert JD, Beteta A, Brugulat A, Cacciaglia R, Cañas A, Deulofeu C, Cumplido I, Dominguez R, Emilio M, Fauria K, Fuentes S, Hernandez L, Huesa G, Huguet J, Marne P, Menchón T, Polo A, Pradas S, Rodriguez-Fernandez B, Sala-Vila A, Sánchez-Benavides G, Salvadó G, Soteras A, Vilanova M, 2021b. Perivascular spaces are associated with tau pathophysiology and synaptic dysfunction in early Alzheimer's continuum. Alzheimers Res Ther 13, 135. 10.1186/s13195-021-00878-5 [PubMed: 34353353]
- Wang M-L, Yu M-M, Wei X-E, Li W-B, Li Y-H, 2021. Association of enlarged perivascular spaces with Aβ and tau deposition in cognitively normal older population. Neurobiol Aging 100, 32–38. 10.1016/j.neurobiolaging.2020.12.014 [PubMed: 33477009]
- Wardlaw JM, Benveniste H, Nedergaard M, Zlokovic B. v., Mestre H, Lee H, Doubal FN, Brown R, Ramirez J, MacIntosh BJ, Tannenbaum A, Ballerini L, Rungta RL, Boido D, Sweeney M, Montagne A, Charpak S, Joutel A, Smith KJ, Black SE, 2020. Perivascular spaces in the brain: anatomy, physiology and pathology. Nat Rev Neurol 16, 137–153. 10.1038/s41582-020-0312-z [PubMed: 32094487]

Kapoor et al.

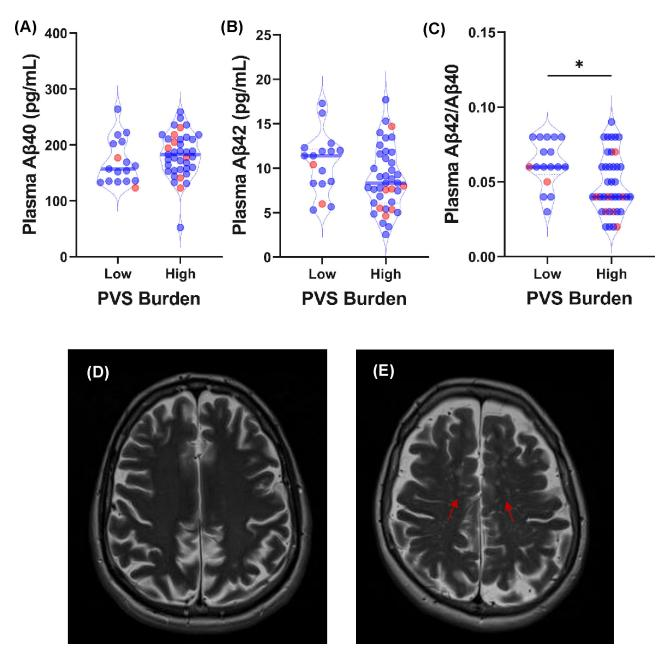

Figure I. Plasma levels of (A) Aβ40 and (B) Aβ42 and (C)Aβ42/Aβ40 ratio by (D) Low and (E) High Enlarged Perivascular Spaces Burden *Note:* Red data points represent MCI participants.

Table I.

Participant Characteristics, Demographics and Vascular Risk Factors

	All (N = 56)	High PVS Burden (N = 39)	Low PVS Burden (N = 17)	p-value
Age (Years), M (SD)	68.2 (6.5)	68.7 (6.7)	66.8 (6.1)	.316
Sex (Male), N (%)	17 (30.4)	9 (23.1)	8 (47.1)	.073
Education (Years), M (SD)	16.2 (2.5)	16.4 (2.3)	15.8 (3.0)	.446
Aβ40 (pg/mL), M (SD)	178.4 (40.0)	182.3 (40.0)	169.4 (39.9)	.273
Aβ42 (pg/mL), M (SD)	9.4 (3.6)	8.8 (3.6)	10.5 (3.4)	.097
Aβ42/40, M (SD)	.05 (.02)	.05 (.02)	.06 (.02)	.018
<i>APOE4</i> Carrier, N (%) ¹	30 (58.8)	22 (61.1)	8 (53.3)	.607
Vascular Risk Factors, N (%) ²				
Hypertension	19 (34.5)	13 (33.3)	6 (37.5)	.768
Dyslipidemia	23 (41.8)	18 (46.2)	5 (31.3)	.309
Diabetes	5 (9.1)	2 (5.1)	3 (18.8)	.110
Smoking History	20 (36.4)	13 (33.3)	7 (43.8)	.466
TIA	2 (3.6)	2 (5.1)	0 (0.0)	.356
Cardiovascular Disease	8 (14.5)	8 (20.5)	0 (0.0)	.050
Left Ventricular Hypertrophy	2 (3.6)	2 (5.1)	0 (0.0)	.356
Atrial Fibrillation	4 (7.3)	4 (10.3)	0 (0.0)	.183
White Matter Hyperintensities ³	19 (34.5)	16 (42.1)	3 (17.6)	.078

Note: P-values reported are based on two-tailed t-tests and chi-square tests, not correcting for age.

 $^{I}{\rm Missing}$ for 2 participants with low PVS and 3 participants with high PVS burden.

 2 Missing for 1 participant with low PVS burden.

 3 White matter hyperintensities were scored using the Fazekas scale and frequency of scores over 1 is reported; missing for 1 participant with high PVS.